

TRAITÉ D'ANATOMIE DESCRIPTIVE,

RÉDIGÉ

D'APRÈS L'ORDRE ADOPTÉ A LA FACULTÉ DE MÉDECINE DE PARIS.

PAR M. H. CLOQUET.

PLANCHES.

MYOLOGIE.

CET ATLAS SE DIVISE EN CINQ PARTIES QUI SE VENDENT SÉPARÉMENT.

OSTÉOLOGIE . . . 39 Pl. fig. n. : 13 fr. ; fig. col. : 22 fr. || NÉVROLOGIE . . . 36 Pl. fig. n. : 10 fr. ; fig. col. : 25 fr.
MYOLOGIE . . . 56 Pl. fig. n. : 40 fr. ; fig. col. : 25 fr. || ANGÉIOLOGIE . . . 60 Pl. fig. n. : 18 fr. ; fig. col. : 38 fr.
SPLANCHNOLOGIE et ENÉRGIOLOGIE . . . 45 Pl. fig. n. : 12 fr. ; fig. col. : 27 fr.

PARIS.

LIBRAIRIE MÉDICALE ET SCIENTIFIQUE DE CROCHARD,

PLACE DE L'ÉCOLE DE MÉDECINE, N. 13.

1835.


18102/c

Atlas. Pt iii. Plates

4247

57650





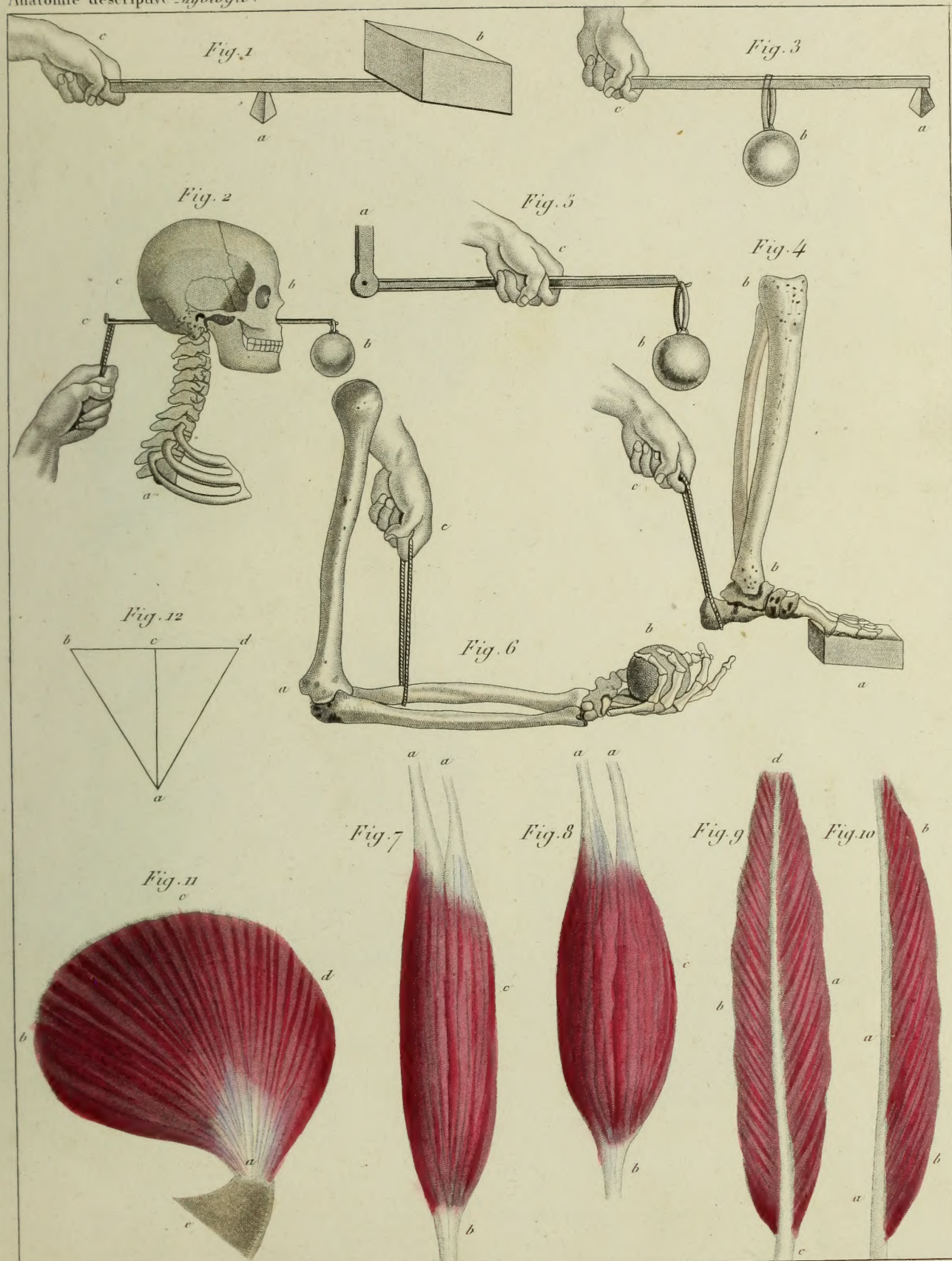

Digitized by the Internet Archive
in 2016

https://archive.org/details/b22014688_0002

Fig. 3



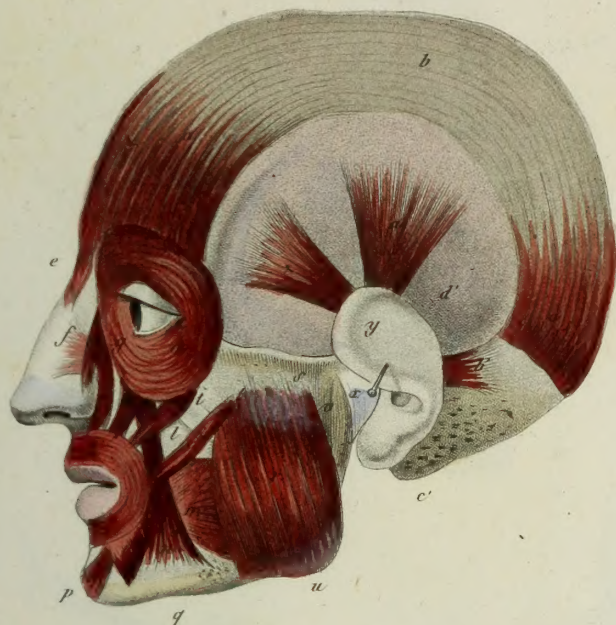

Fig. 1

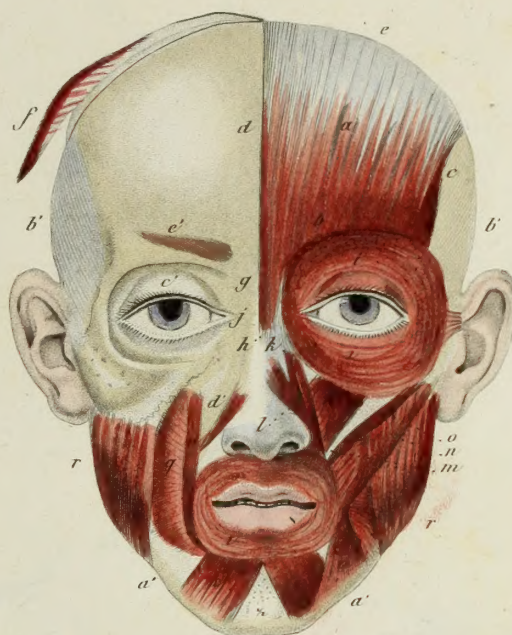

Fig. 4

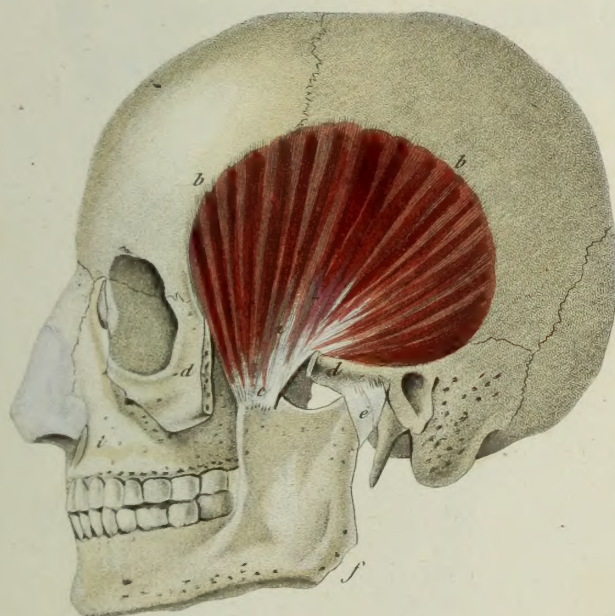

Fig. 2







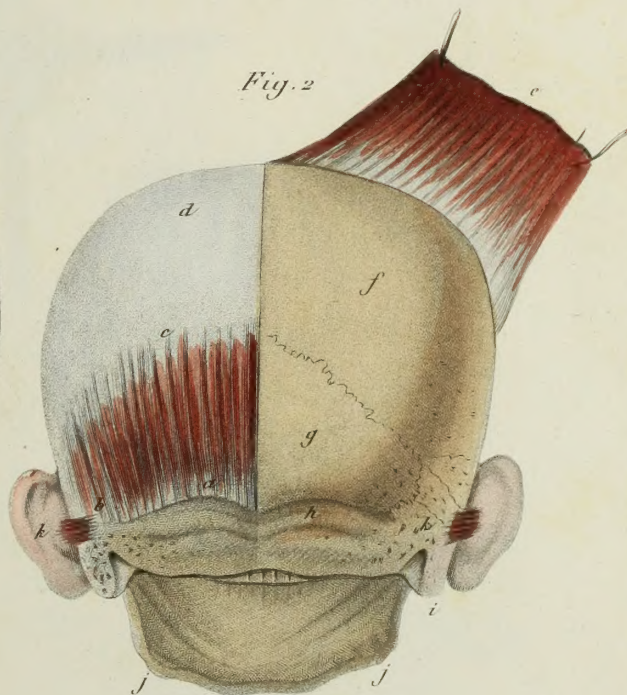

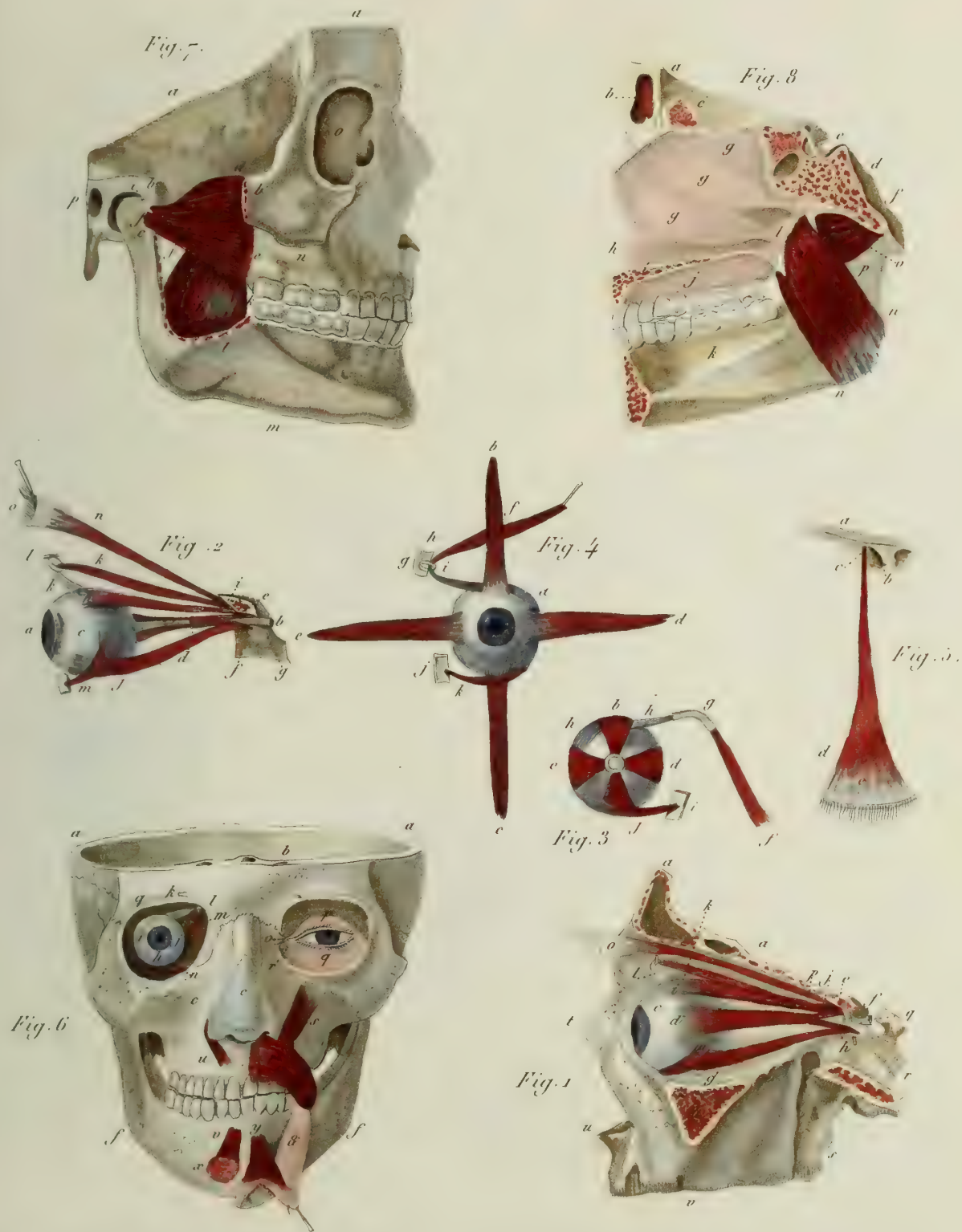

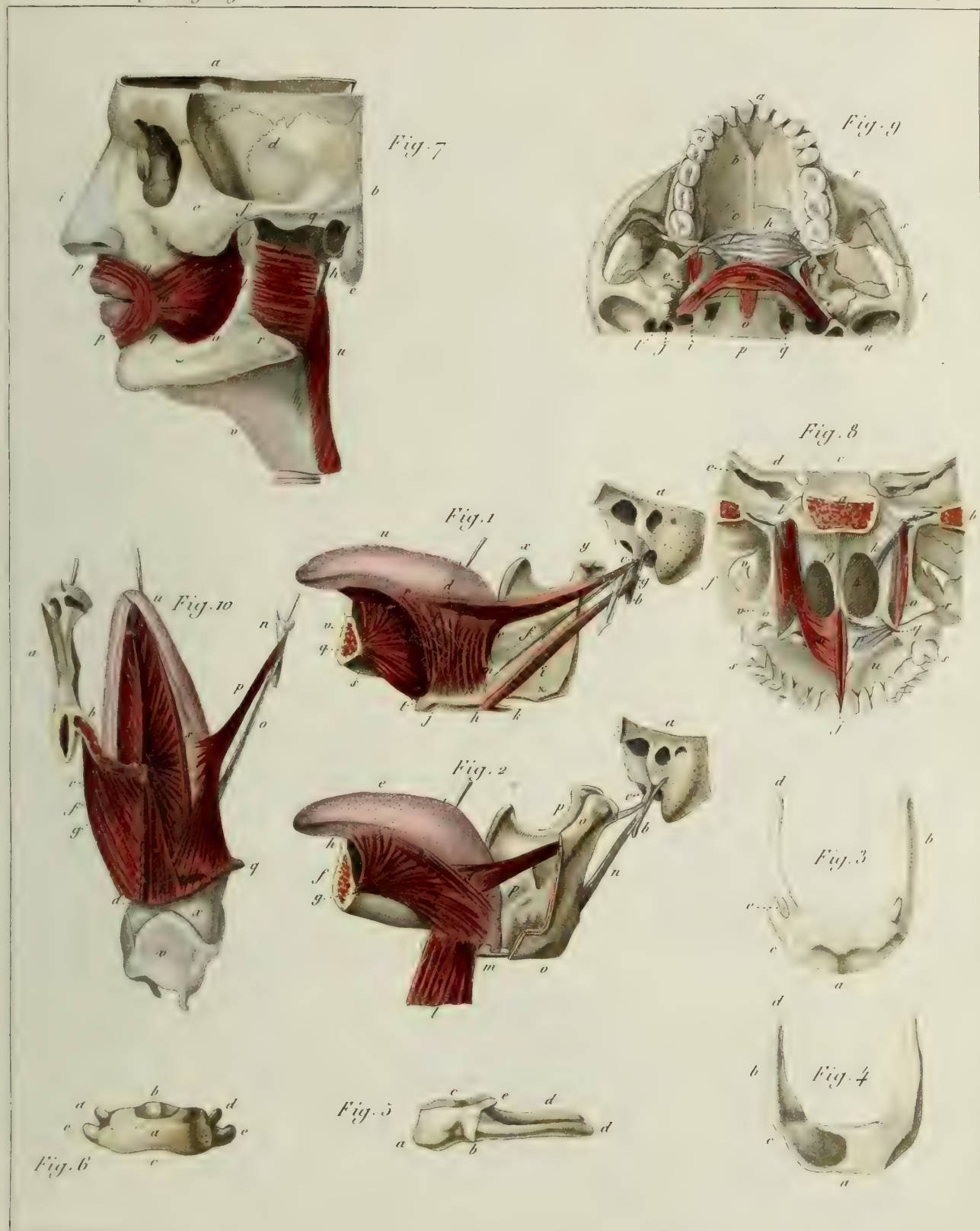

P. Duméril. Dir.

MUSCLES DE LA LANGUE ET DU VOILE DU PALAIS.

Fig. 2

Fig. 1

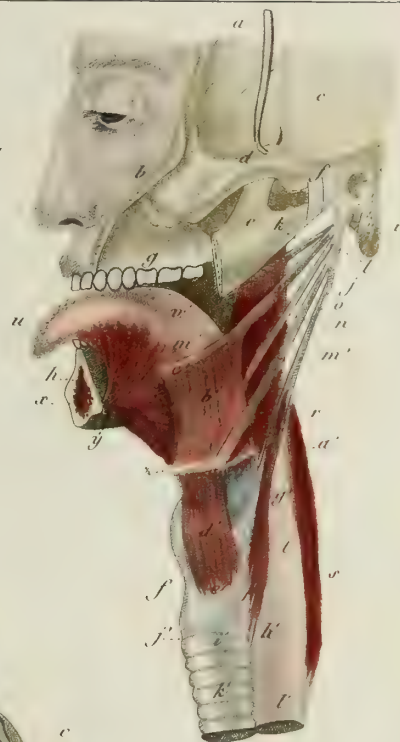

Fig. 3



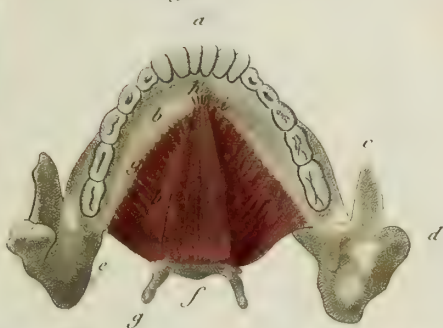

Fig. 5

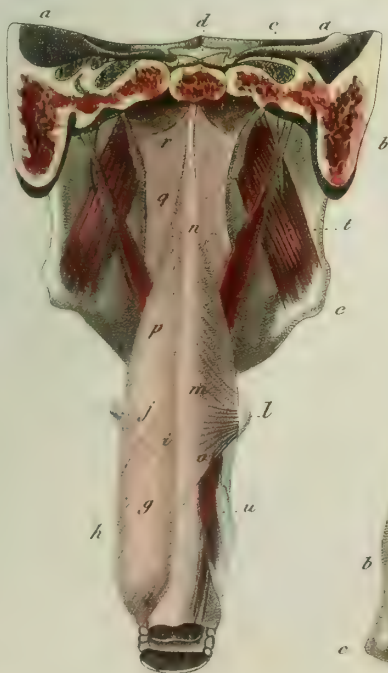

Fig. 6



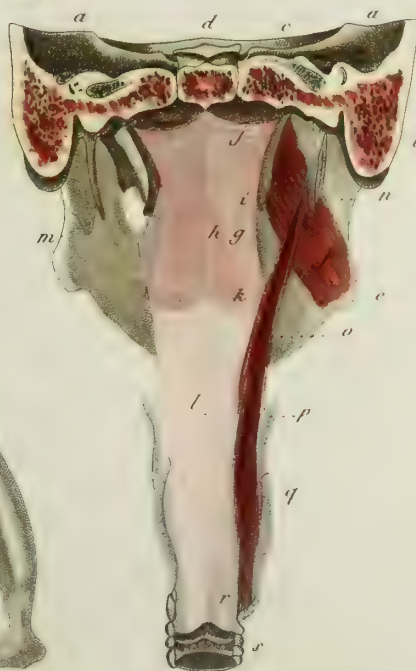

Fig. 4





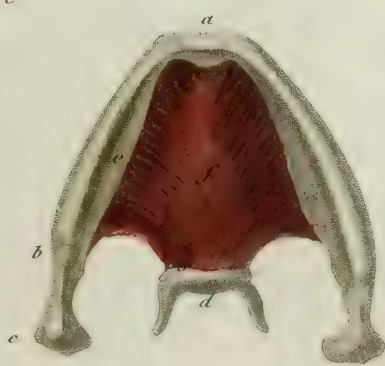

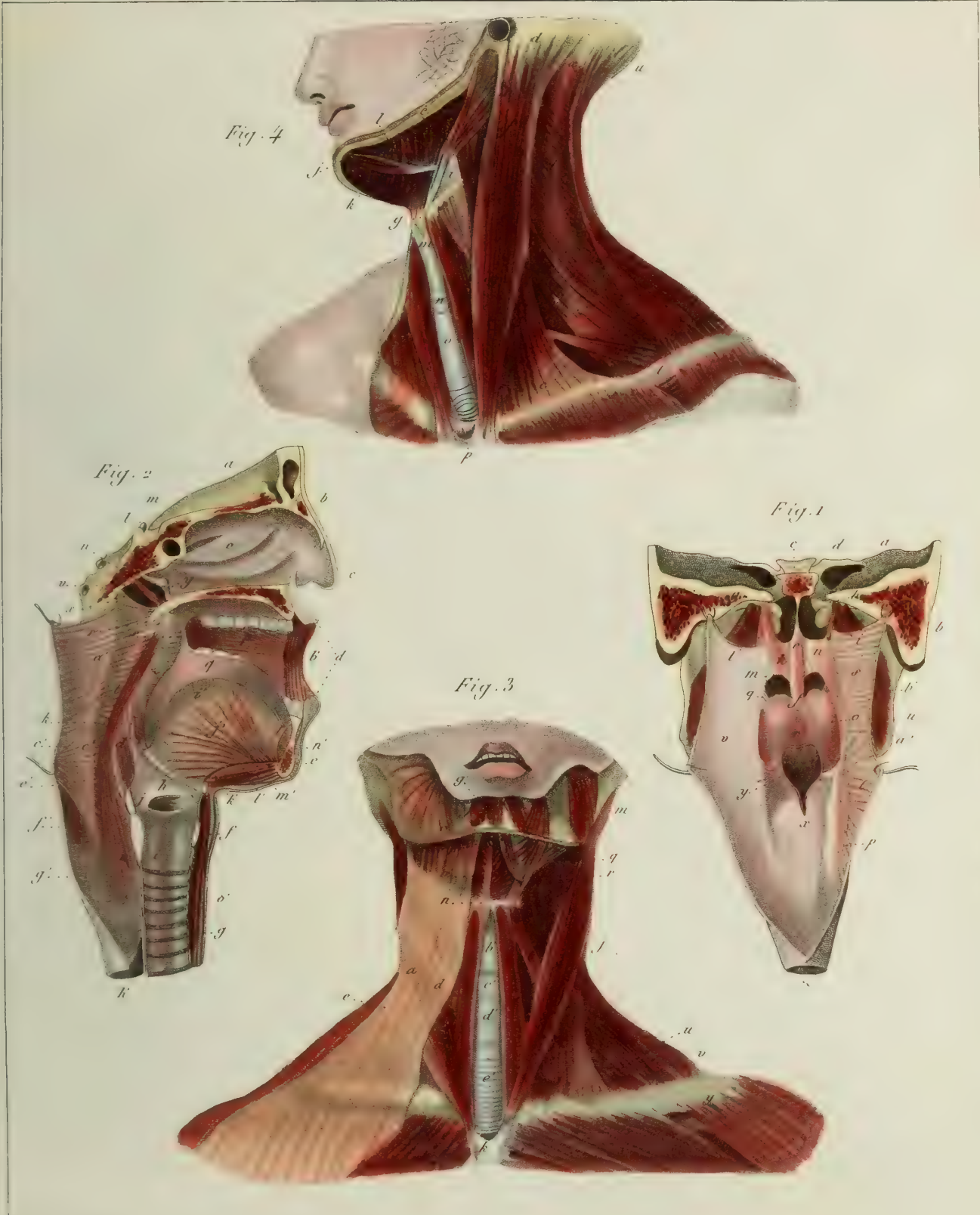

P. Duméril Del.

MUSCLES DU COL ET DU PHARYNX.



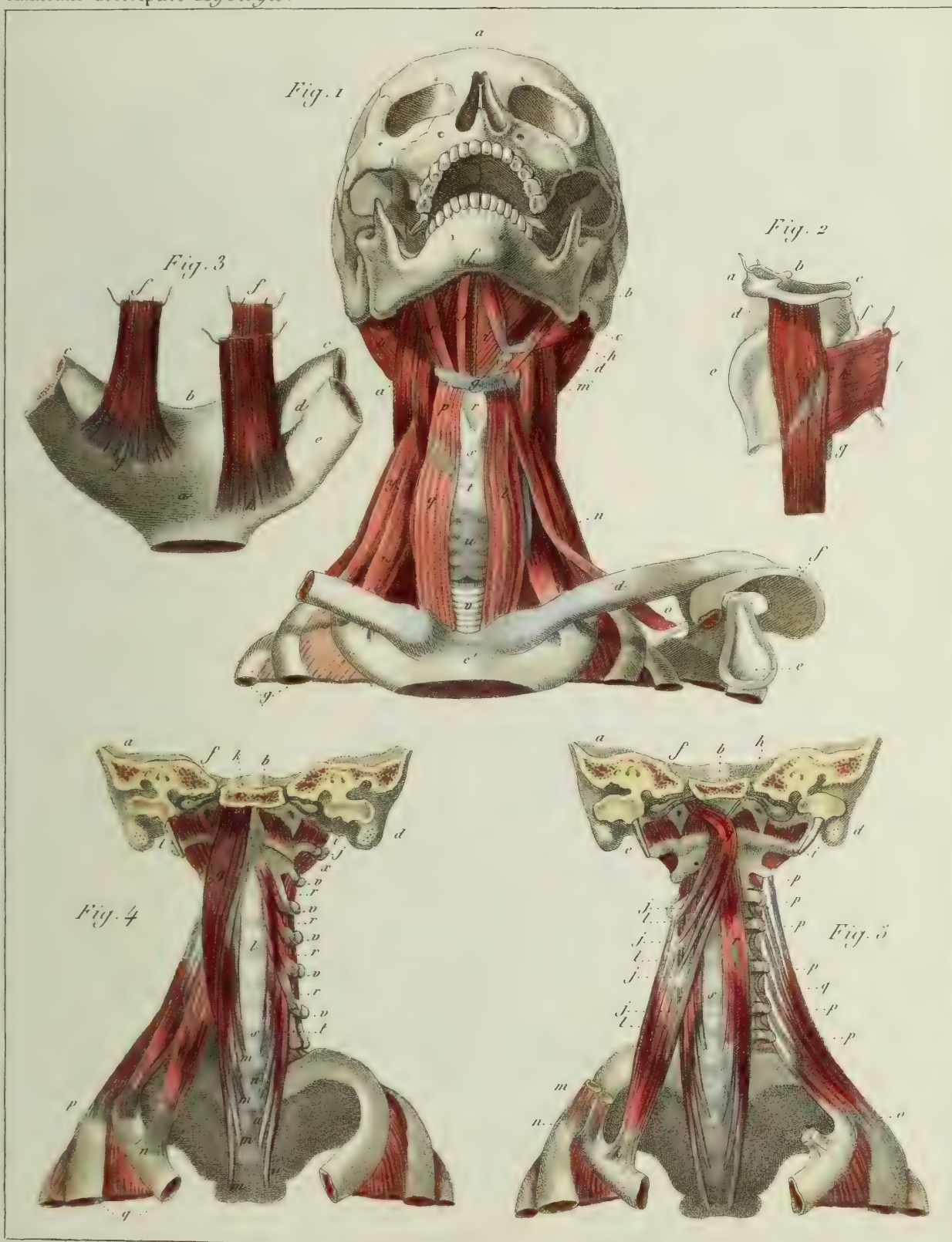

P. Duménil Dir.

MUSCLES DU COU



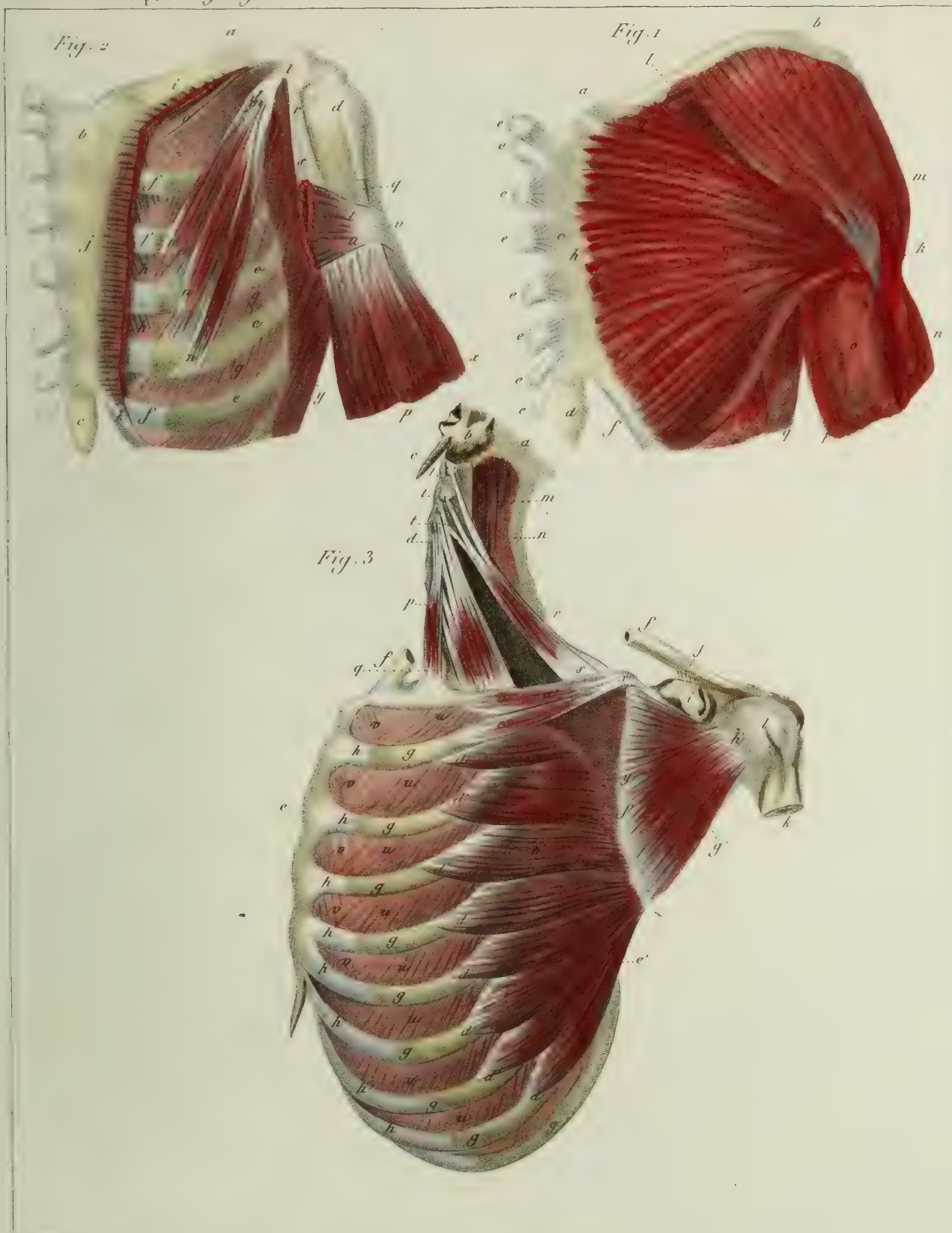

P. Duménil Dir.

MUSCLES DE L'ÉPAULE ET DE LA POITRINE.

Fig. 3

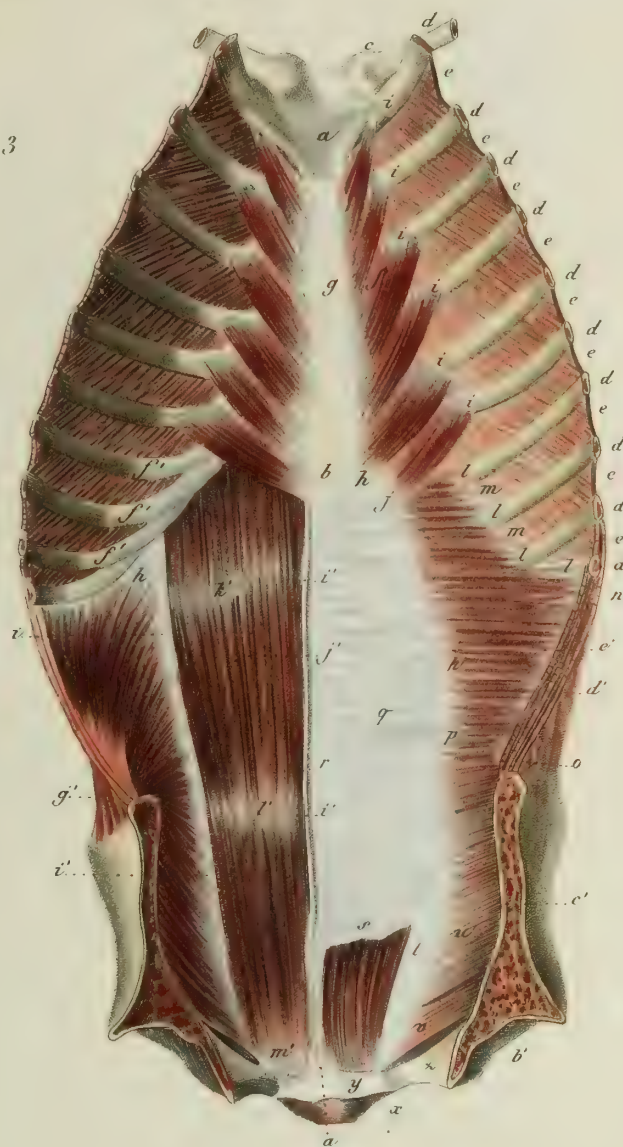

Fig. 1

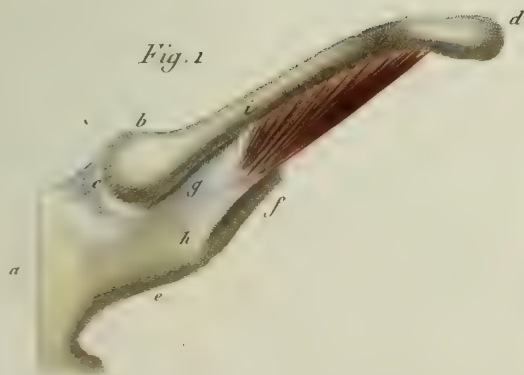

Fig. 2



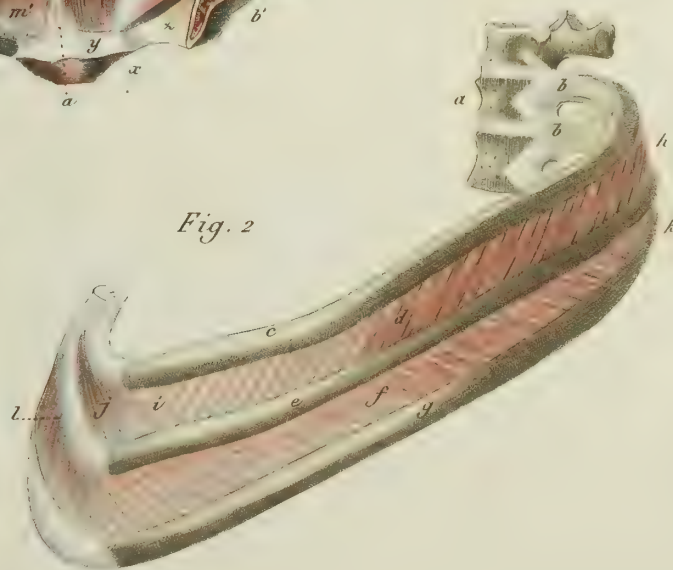

P. Duménil Del.

MUSCLES DU TRONC

Fig. 1



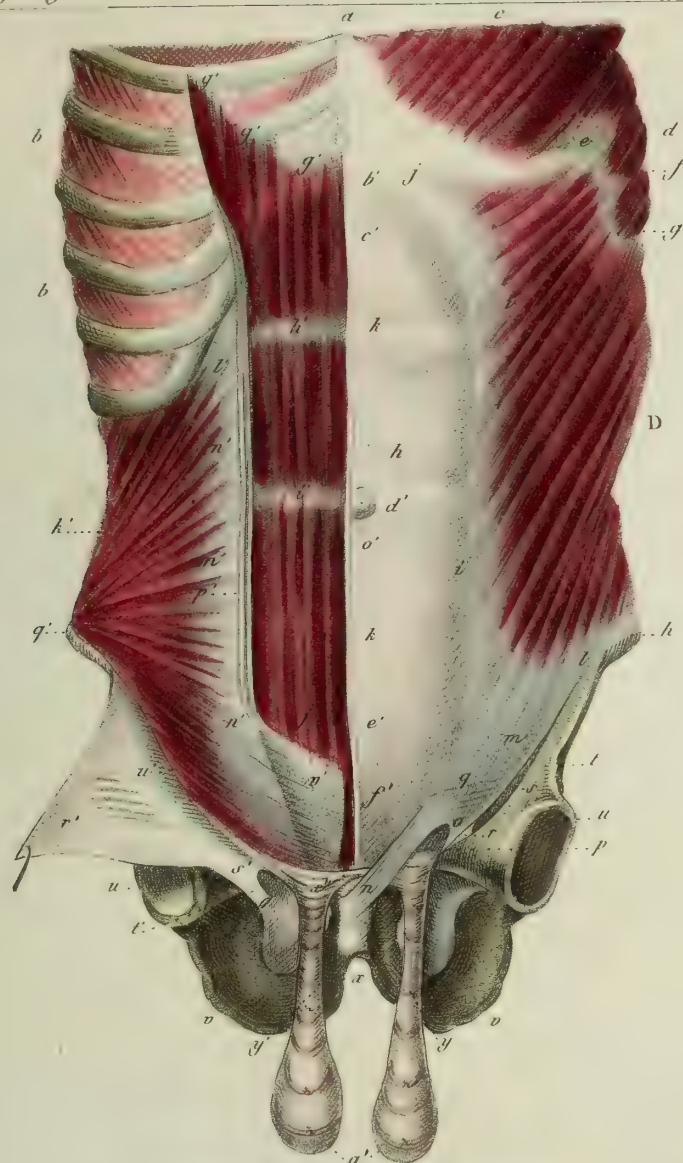

Fig. 2



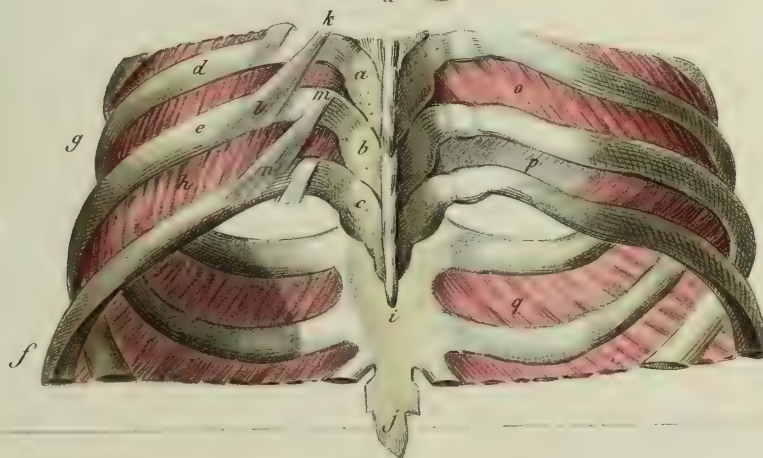

P. Duménil Dir.

MUSCLES DU TRONC.

Fig. 2



Fig. 1

Fig. 1

Fig. 2





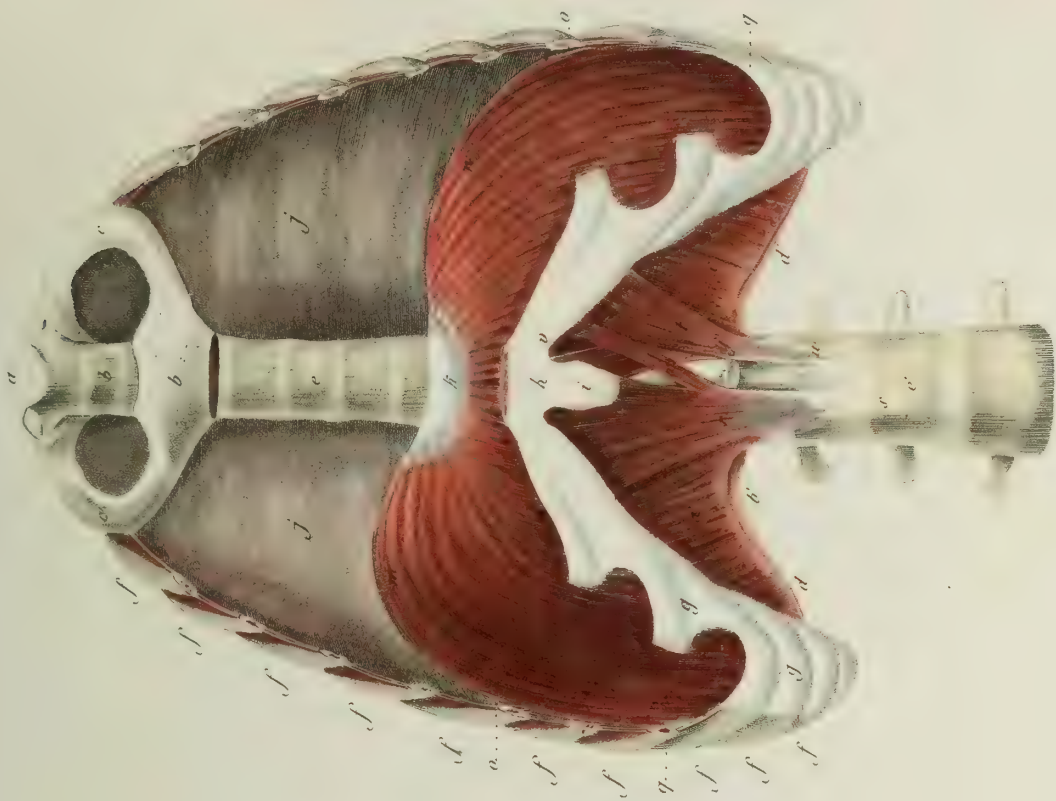

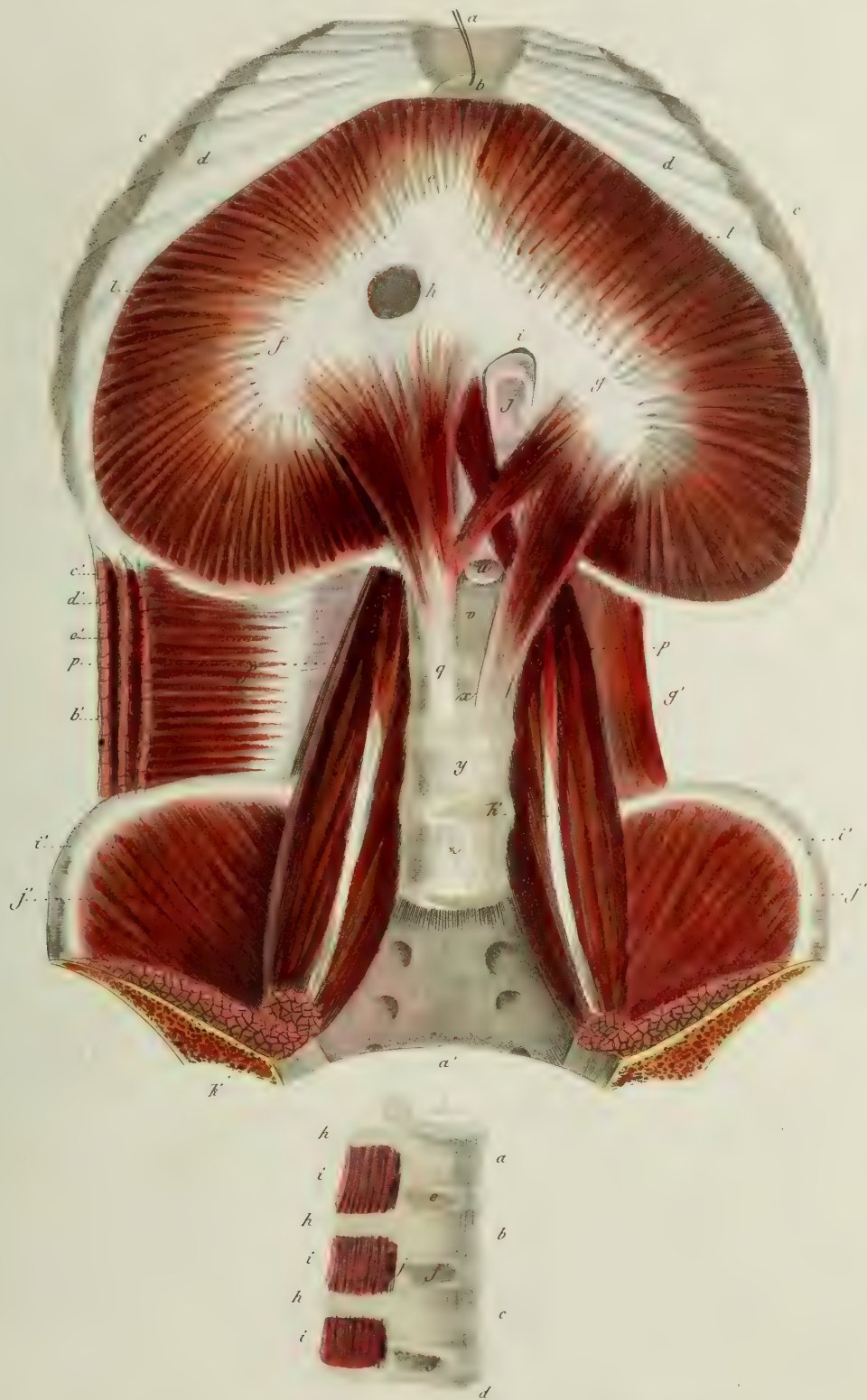

P. Duménil Dir.

MUSCLES DU TRONC

Fig. 1



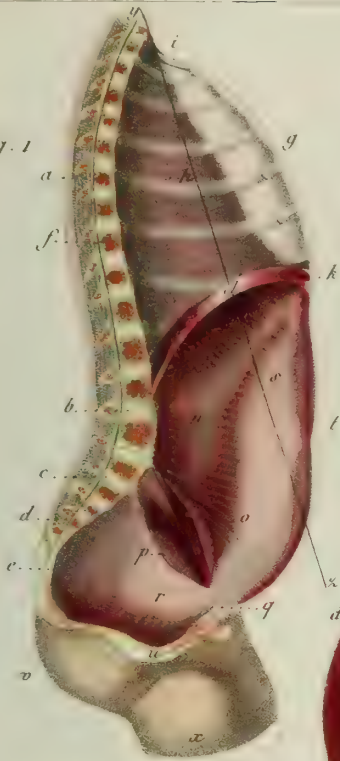

Fig. 2



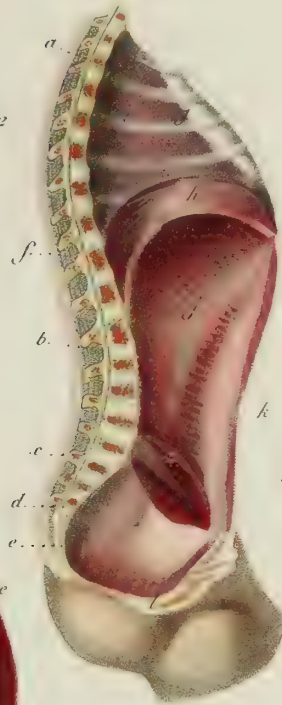

Fig. 3



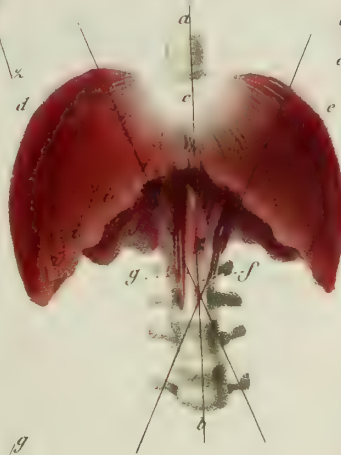

Fig. 4



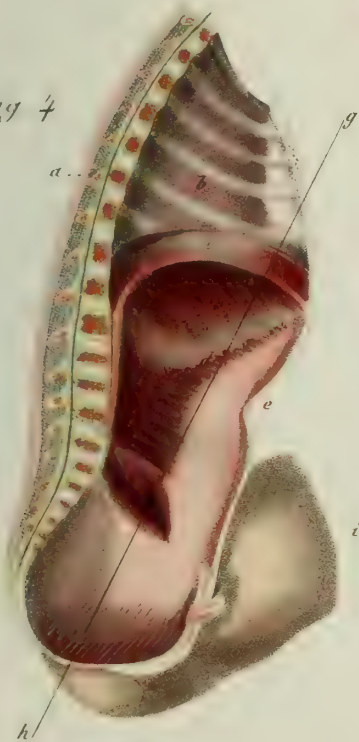

Fig. 5



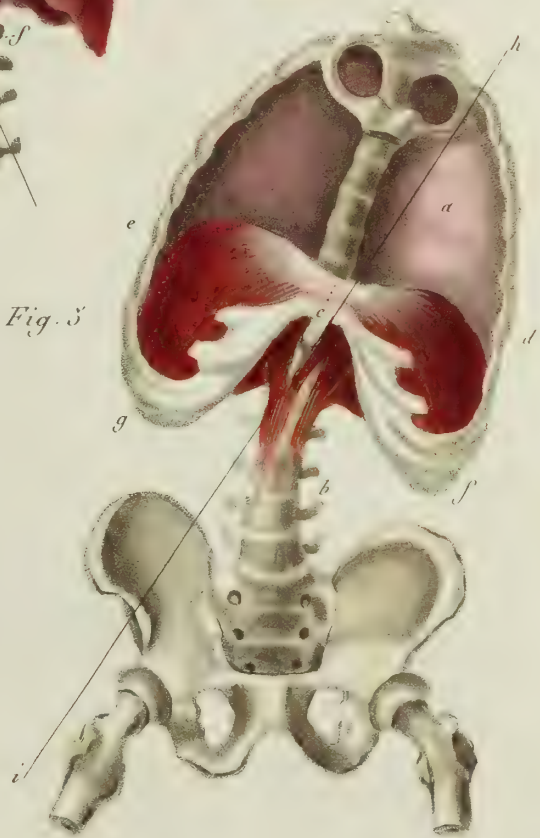

P. Duménil Dir.

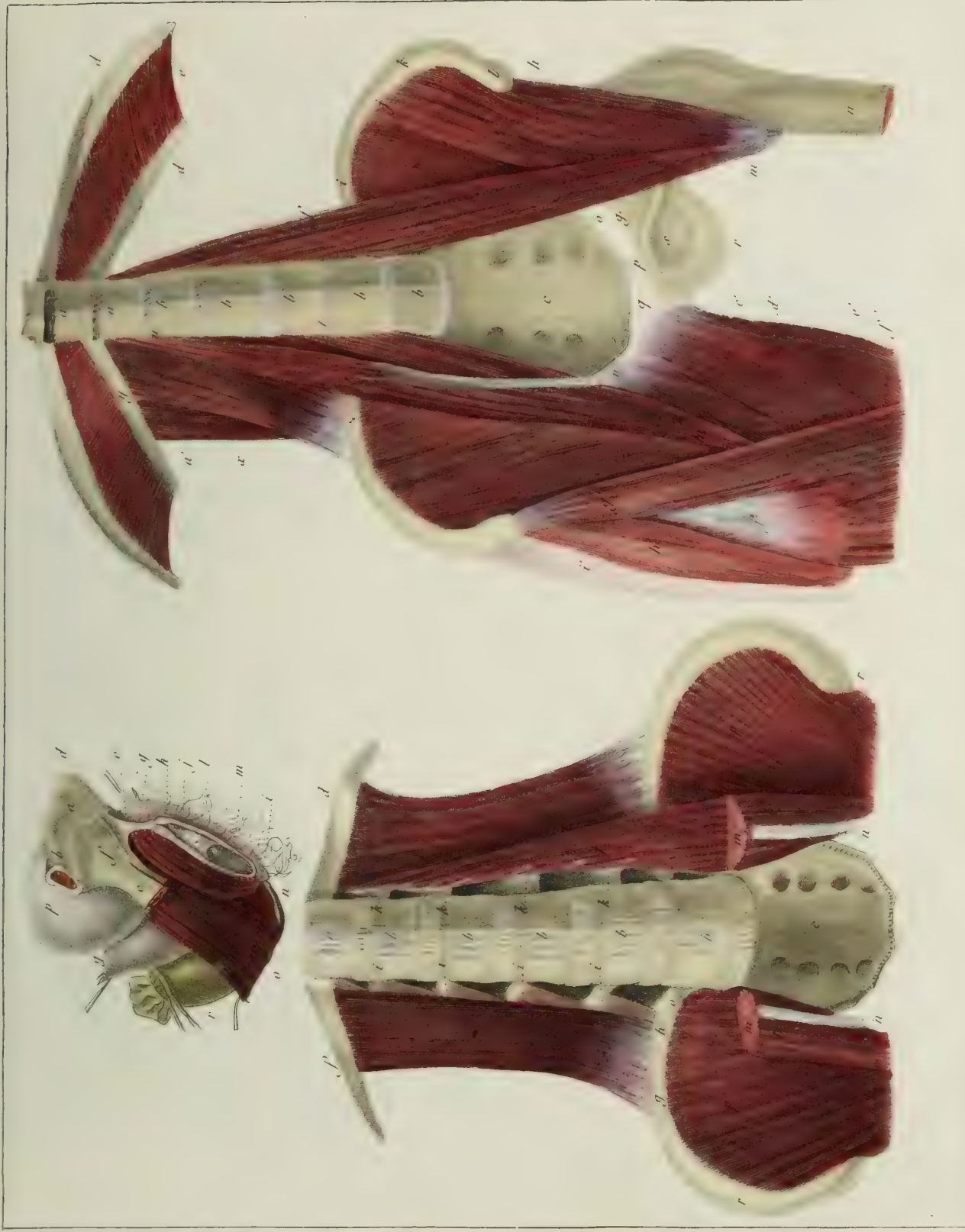

Fig. 1

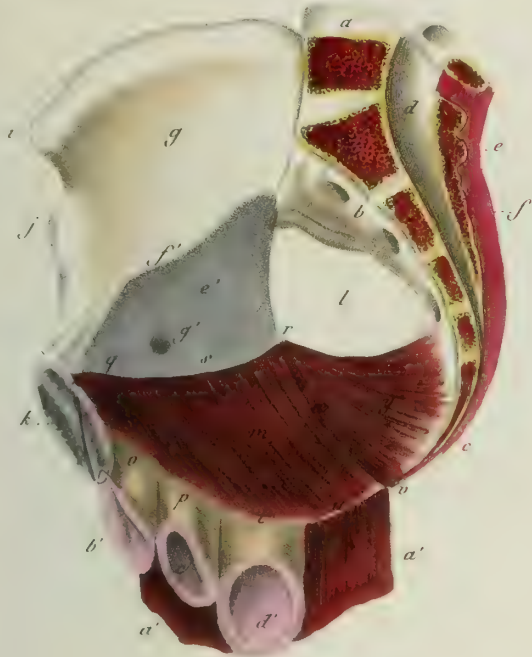

Fig. 2

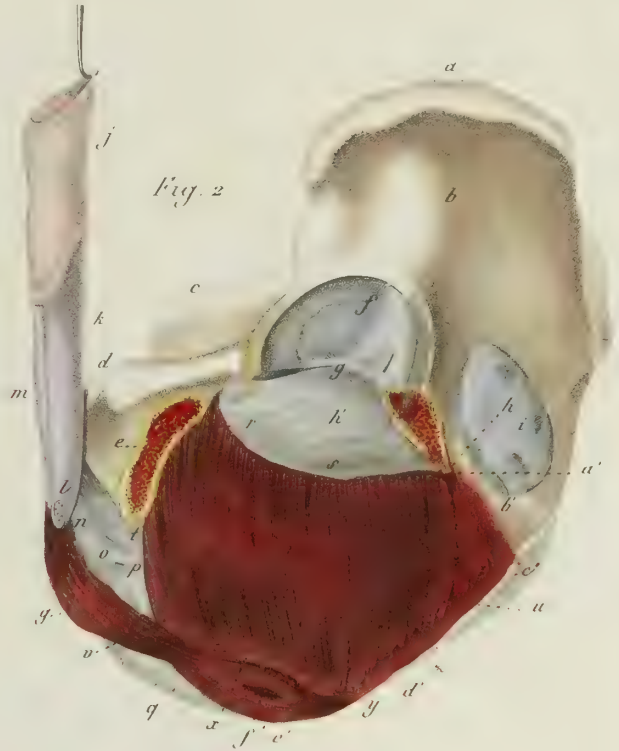

Fig. 3

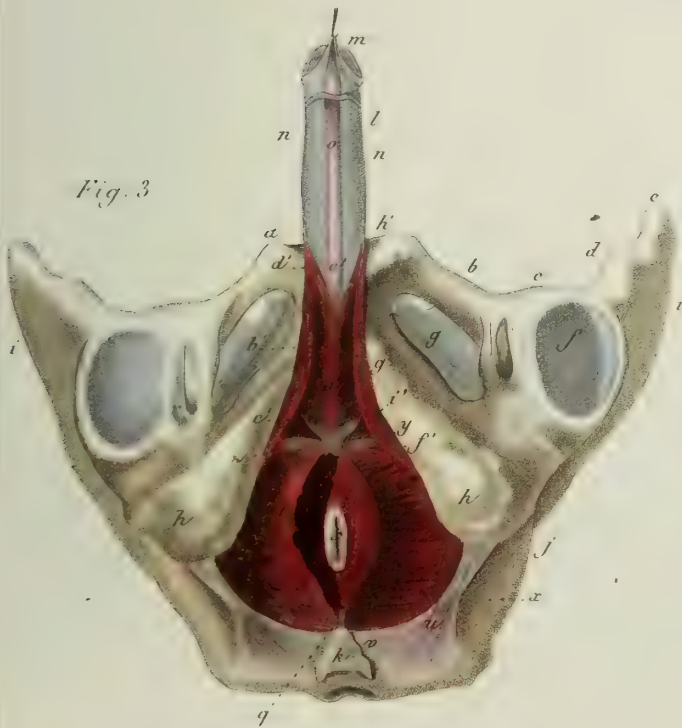

Fig 4



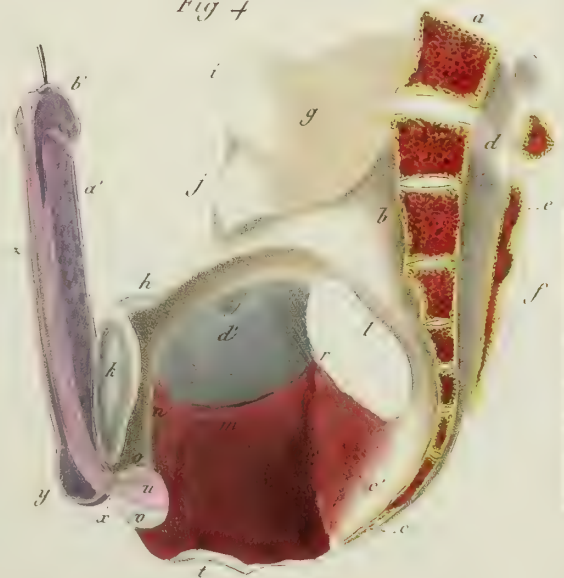

P. Duménil Div^t

MUSCLES DU PÉRINÉ ET DE LA RÉGION ANALE.

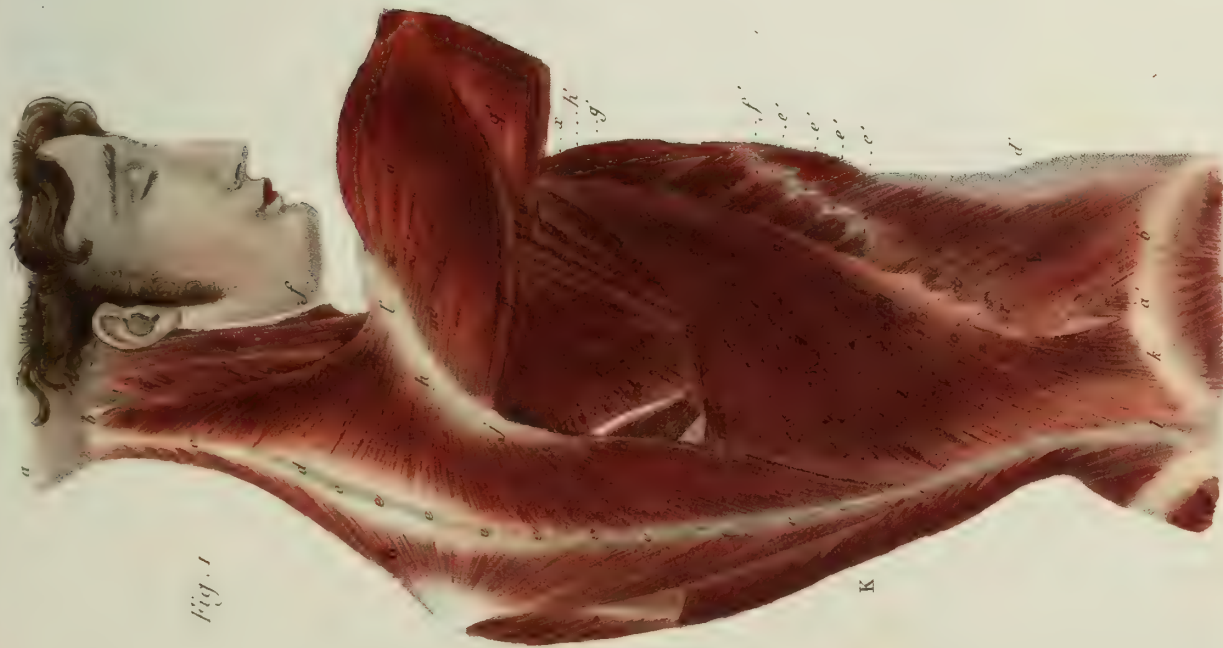

Fig. 1



Fig. 2

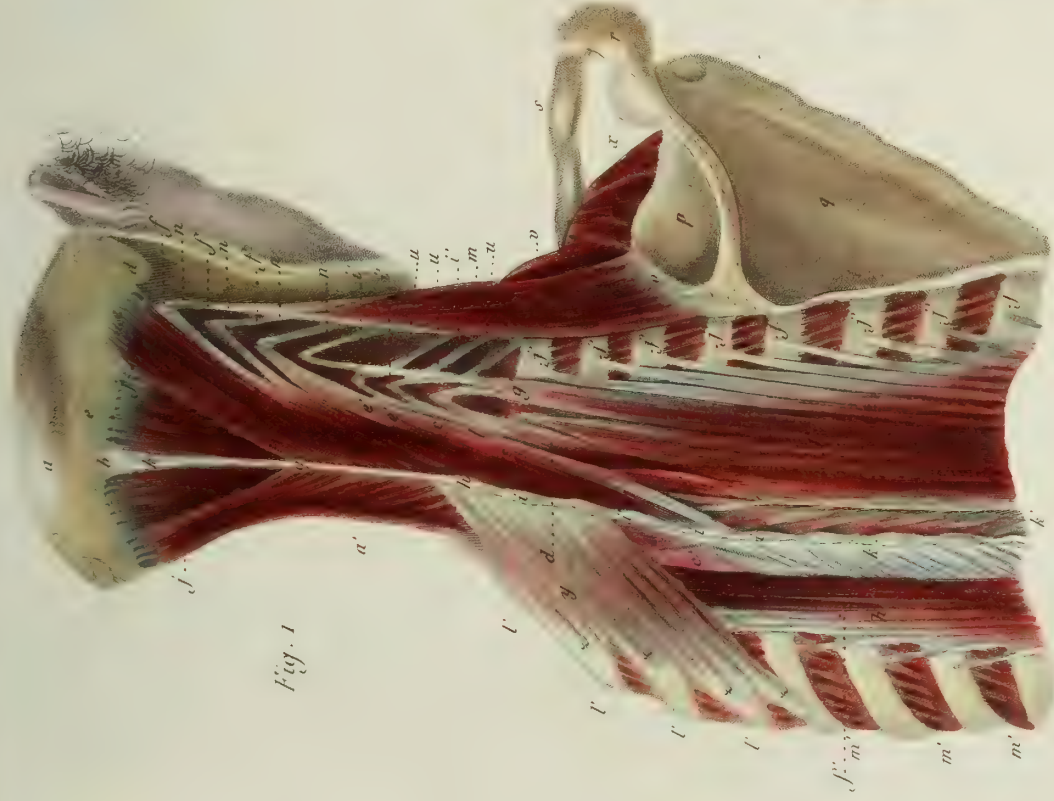

Fig. 1



Fig. 2

MUSCLES DU DOS ET DE LA PARTIE POSTÉRIEURE DU COU.





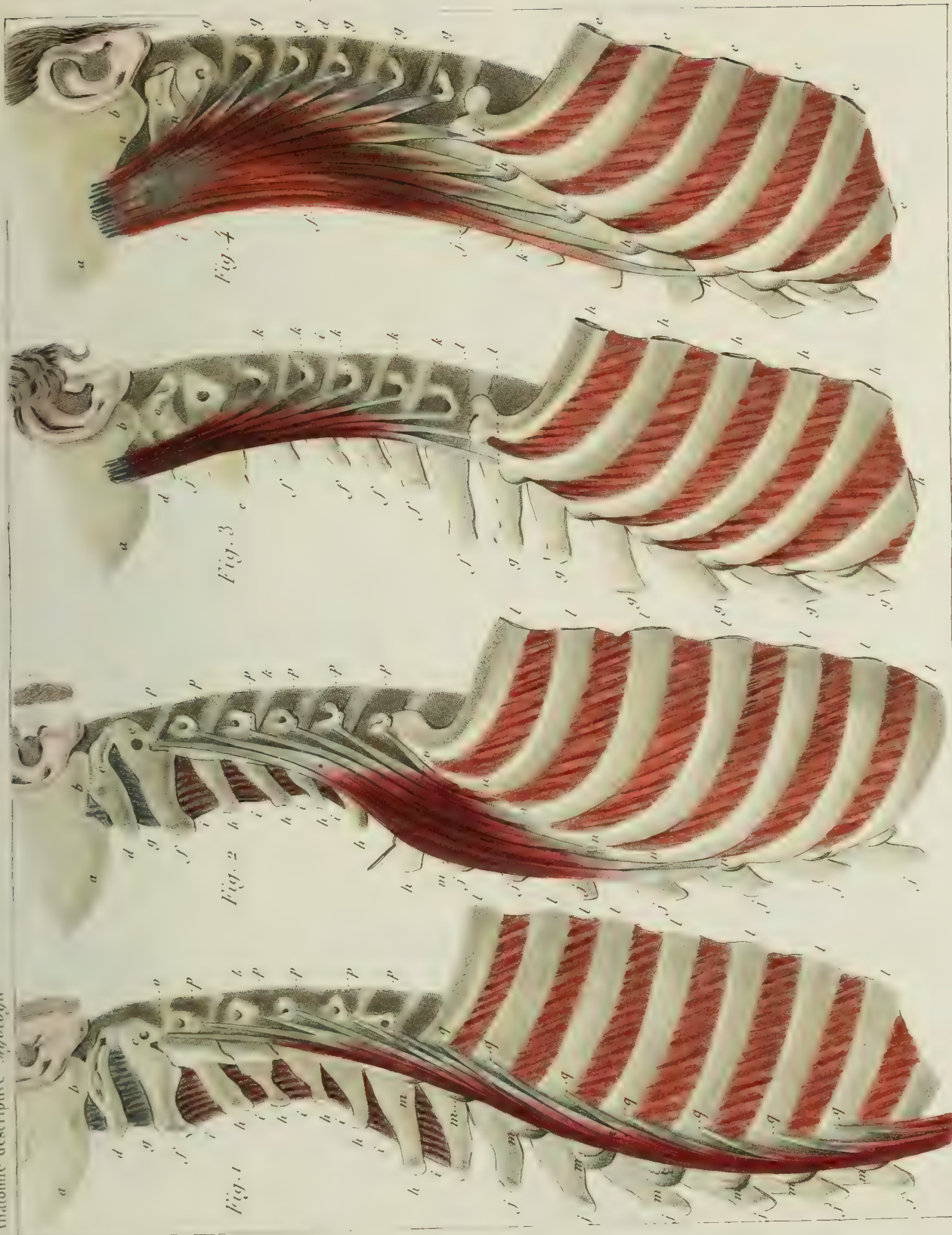

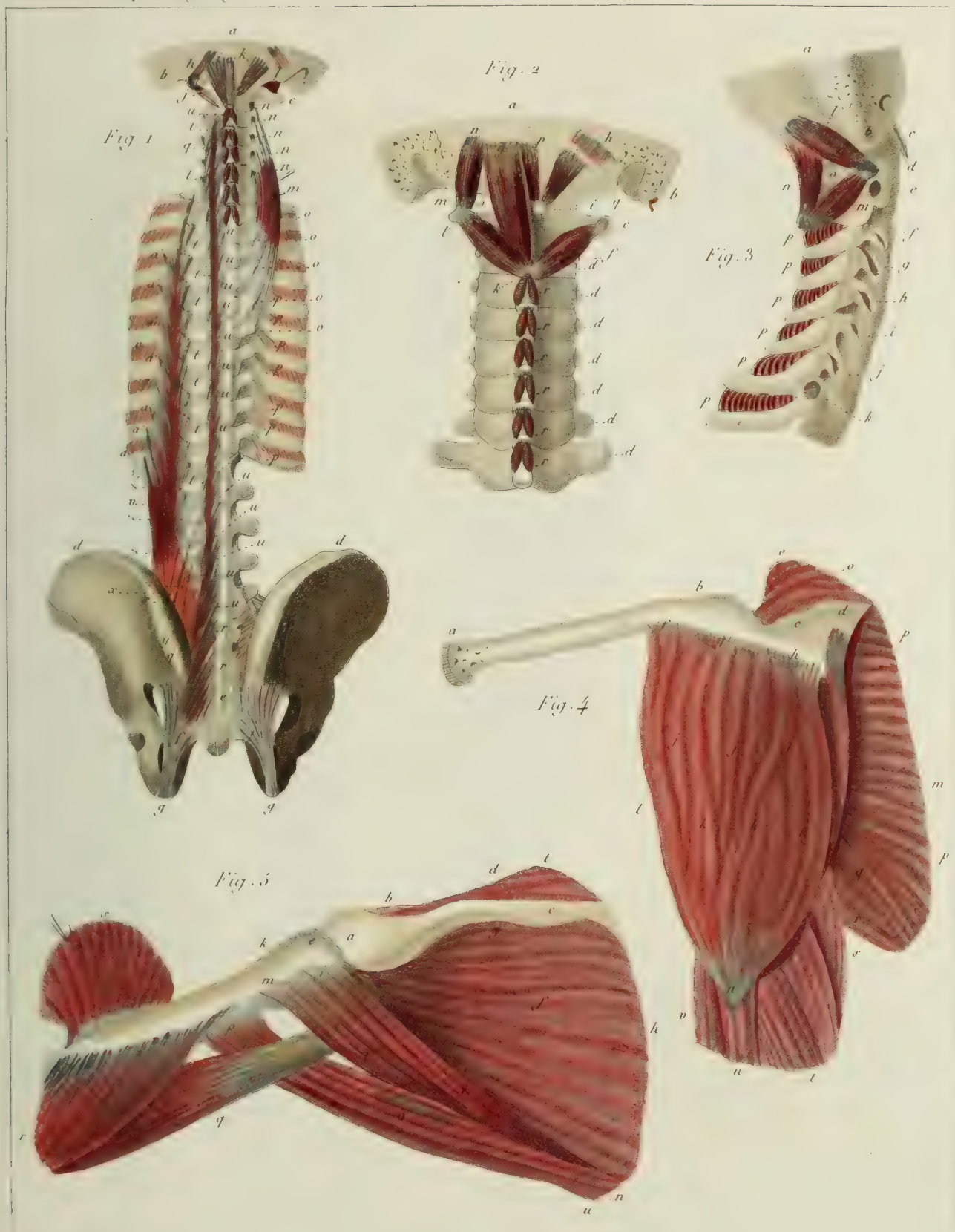

P. Duménil Dir.

MUSCLES DU DOS ET DE L'ÉPAULE.



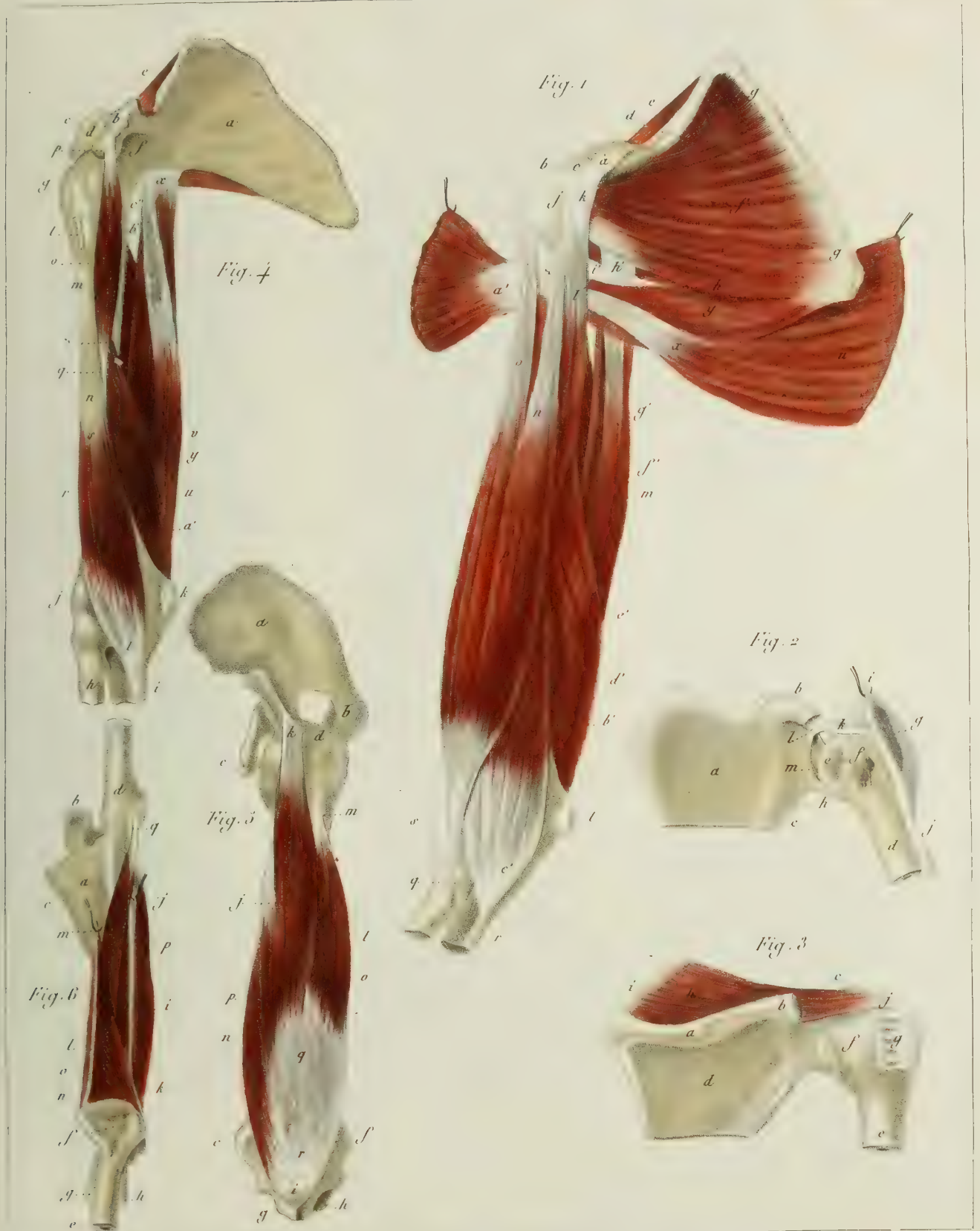

P. Duméril Del.

MUSCLES DE L'ÉPAULE ET DU BRAS.



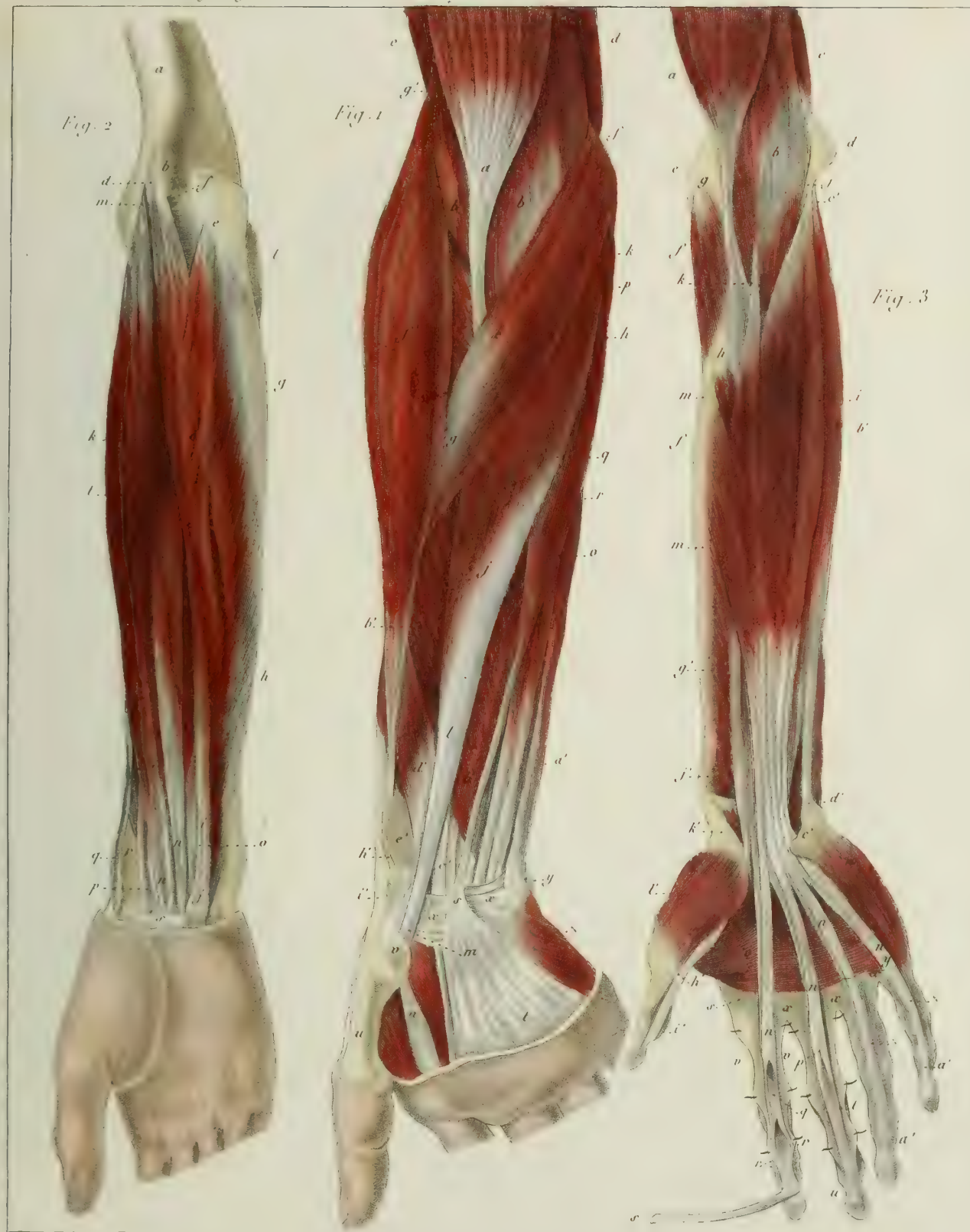

P. Duménil Dir.

MUSCLES DE LA RÉGION ANTÉRIEURE DE L'AVANT BRAS.



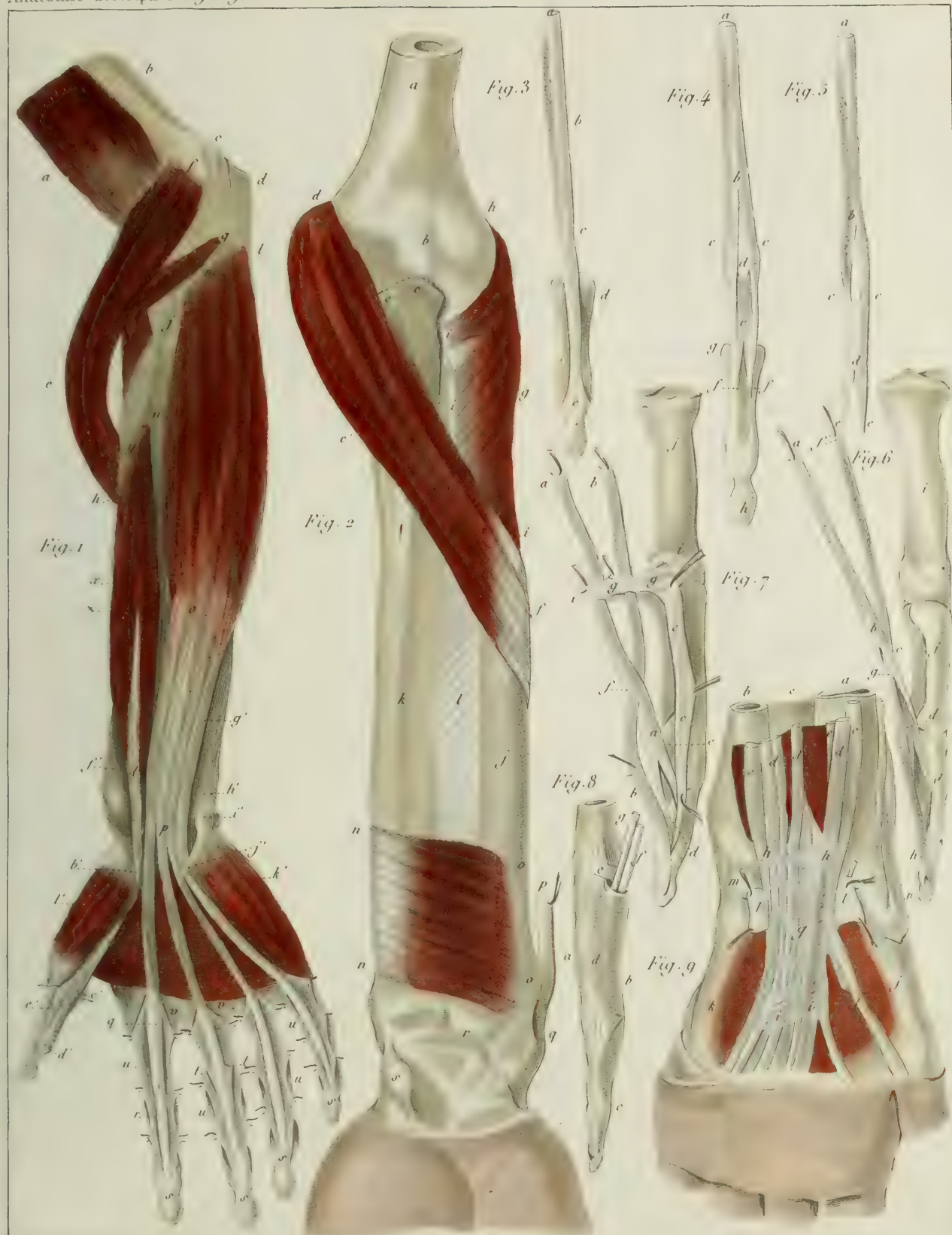

P. Duménil Dir.

MUSCLES DE L'AVANT BRAS ET DE LA MAIN.

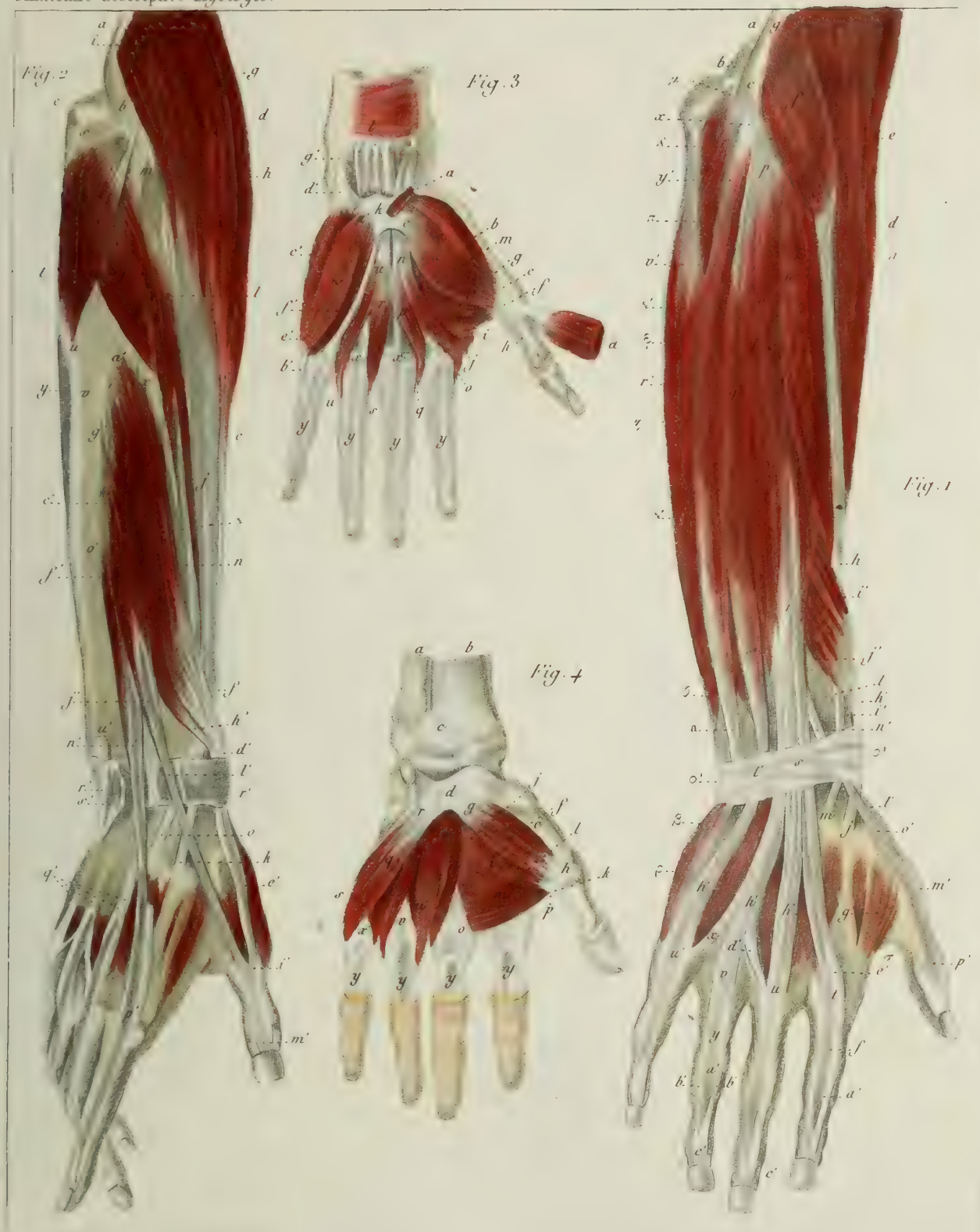

P. Duménil Dir.

MUSCLES DE L'AVANT BRAS ET DE LA MAIN.



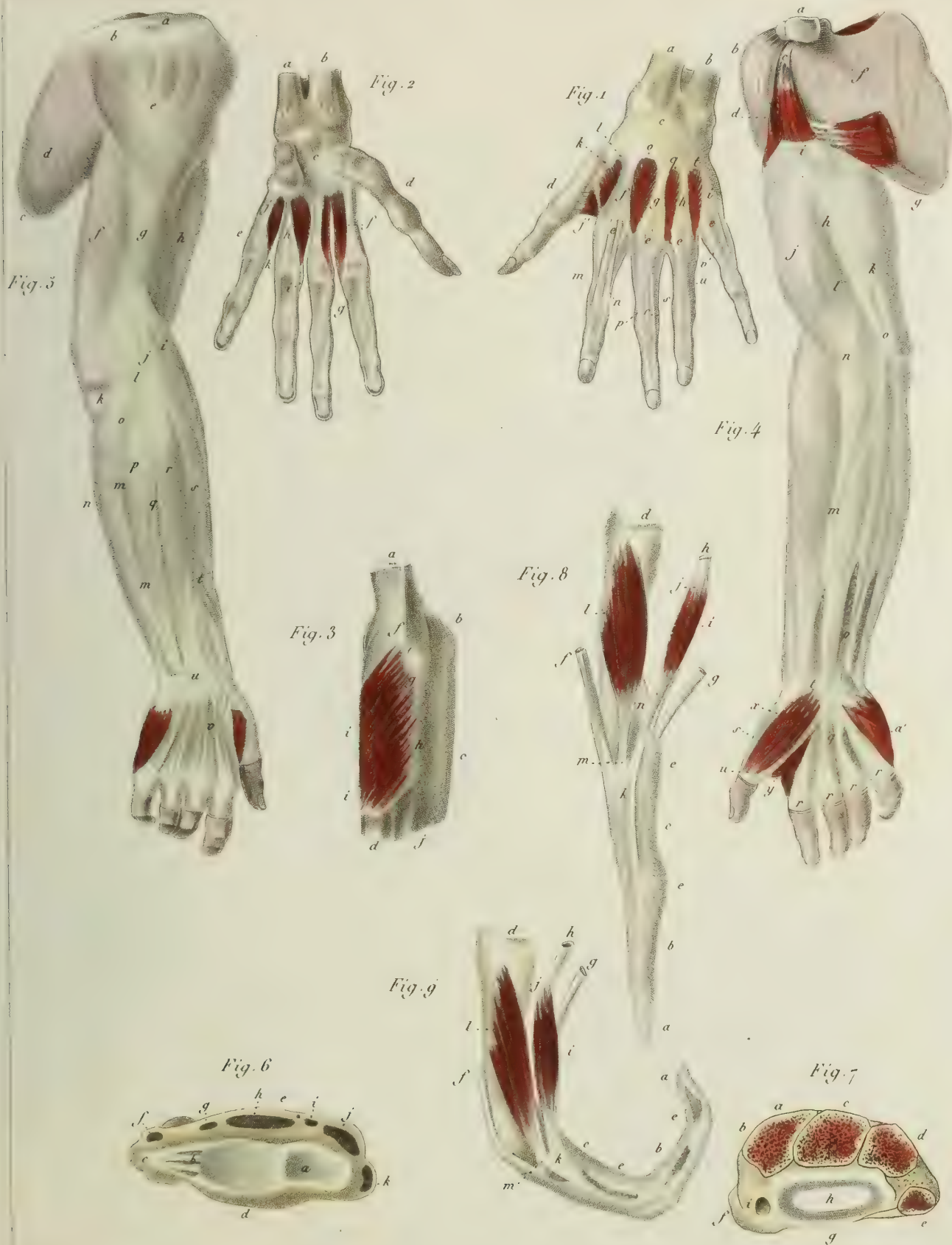

P. Duméril Dir.





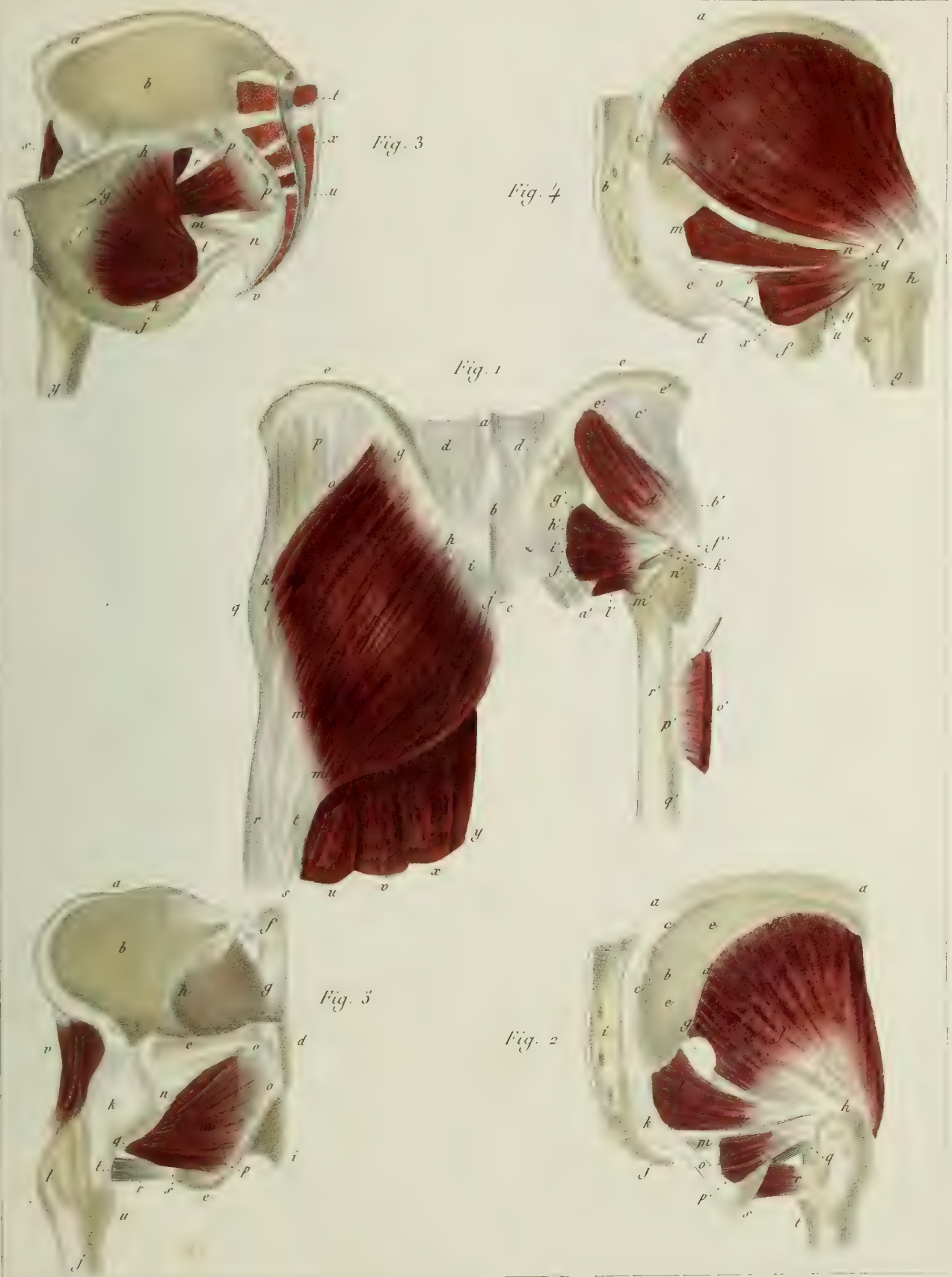

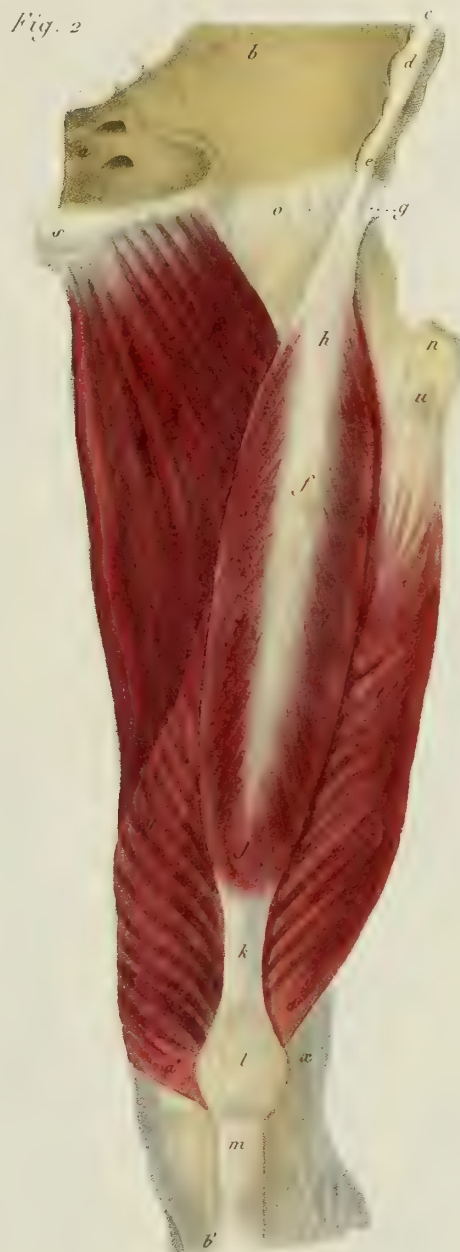

P. Dumeuil Del.

MUSCLES DE LA CUISSE.

Fig. 1



Fig. 3



Fig. 2



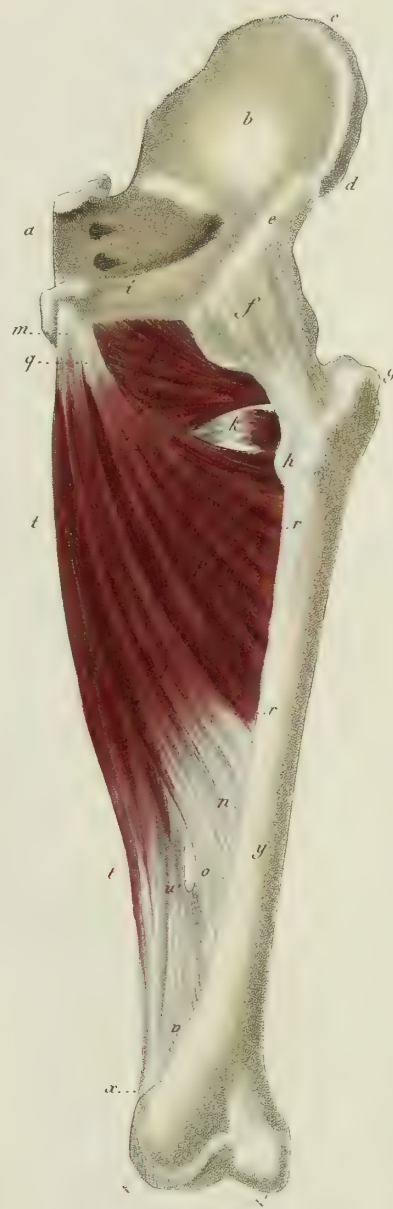

Fig. 1



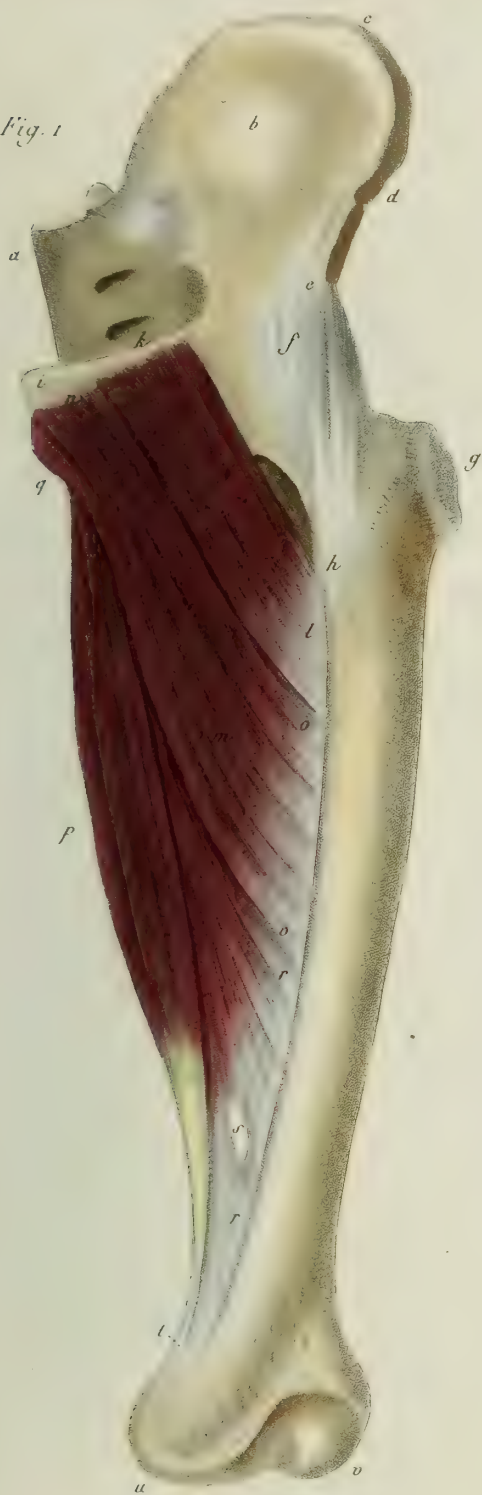

Fig. 2





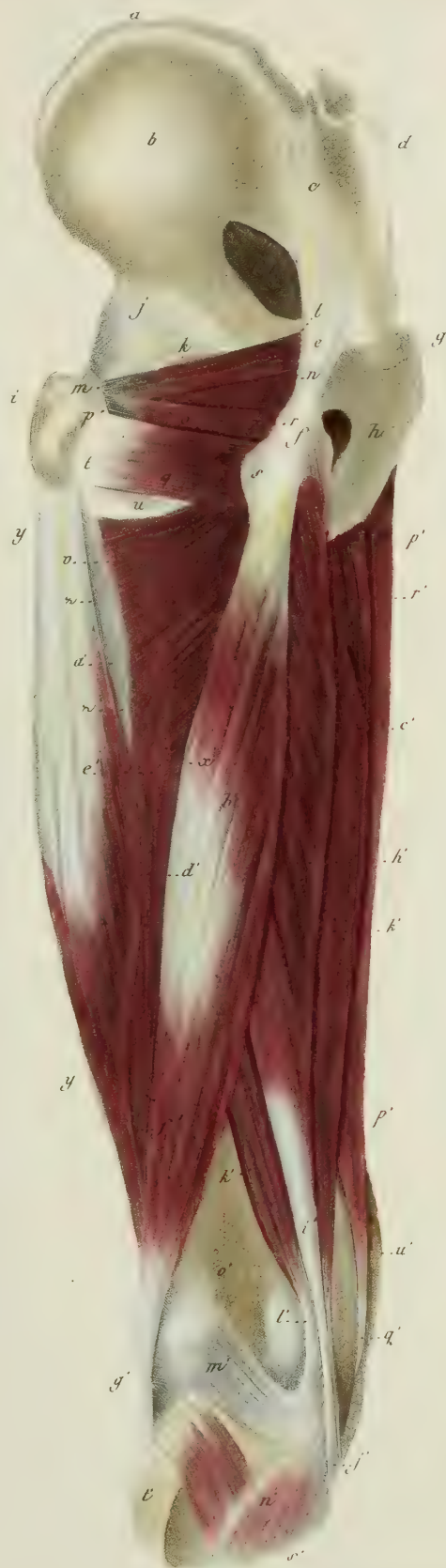

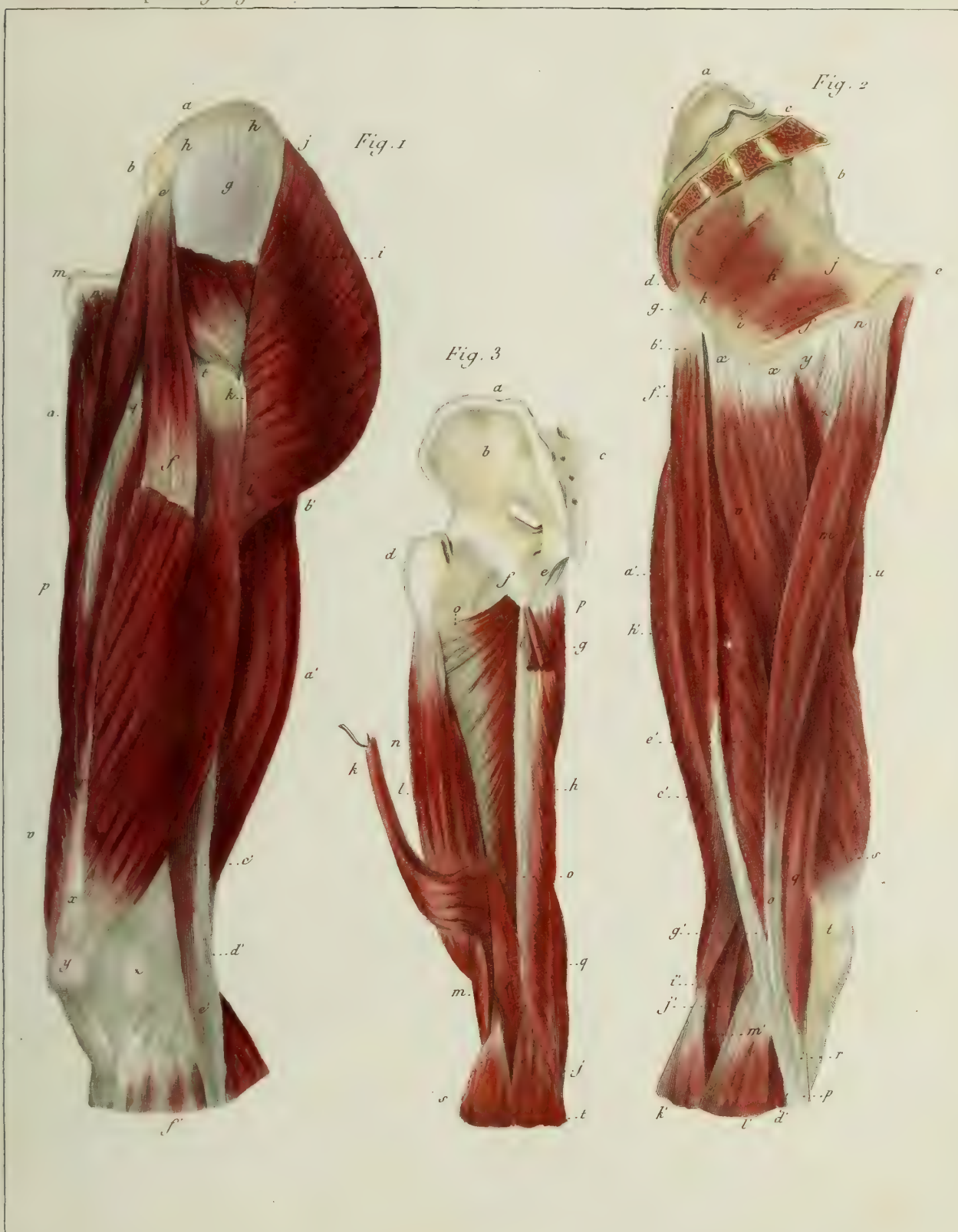

P. Duménil Dir!

MUSCLES DE LA CUISSE.



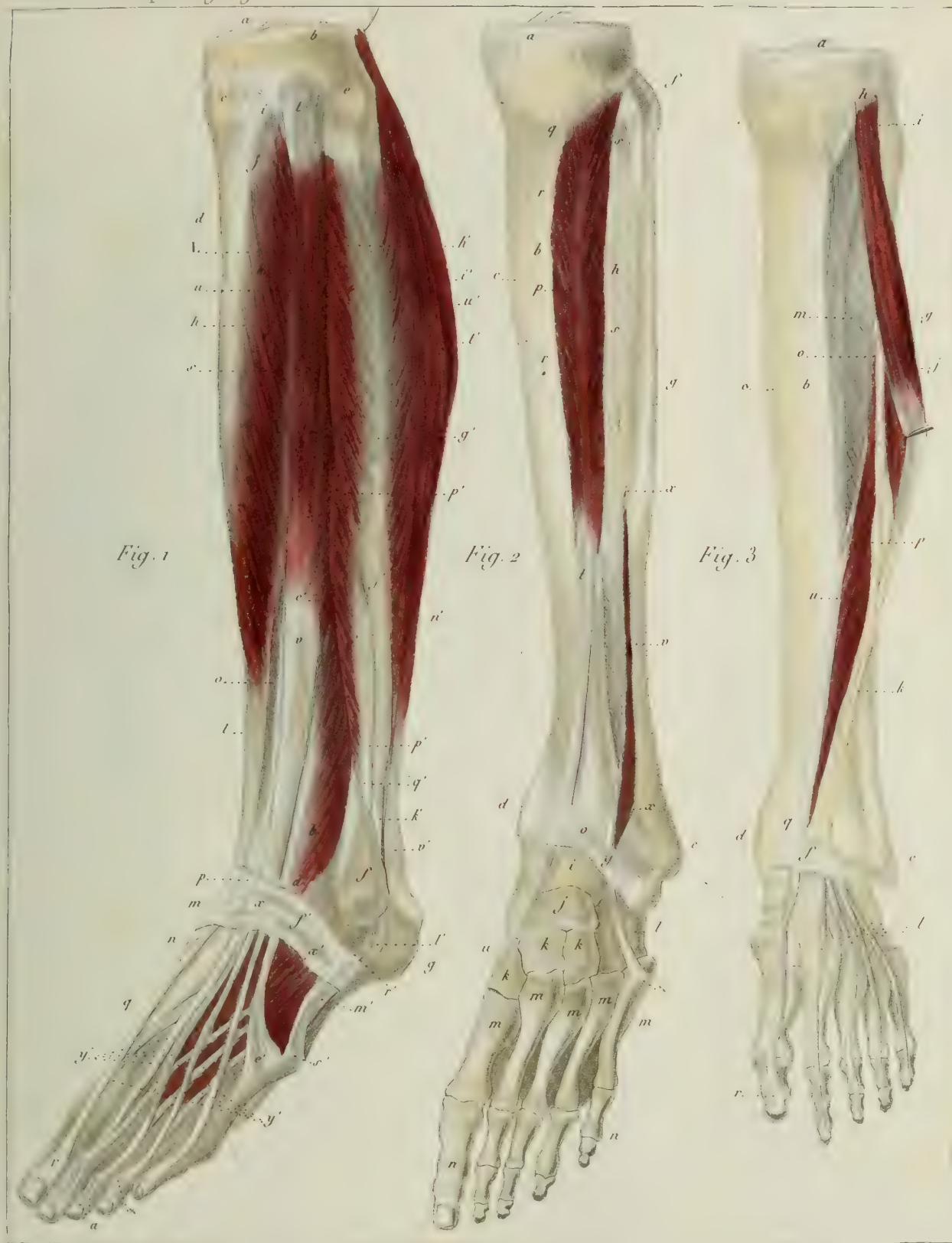

P. Dumenil Dir.

MUSCLES DE LA JAMBE.



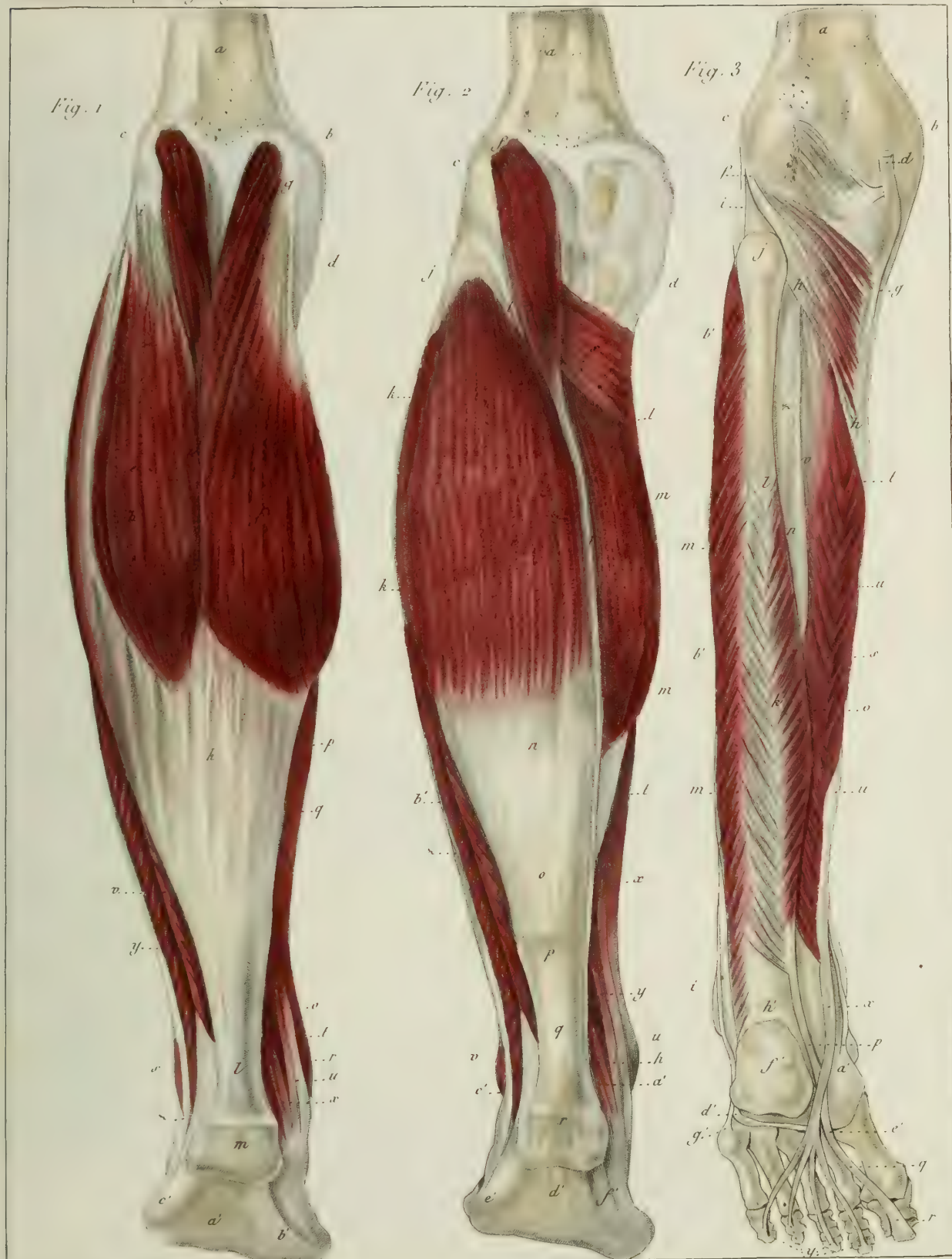

P. Duméril Del.

MUSCLES DE LA JAMBE.

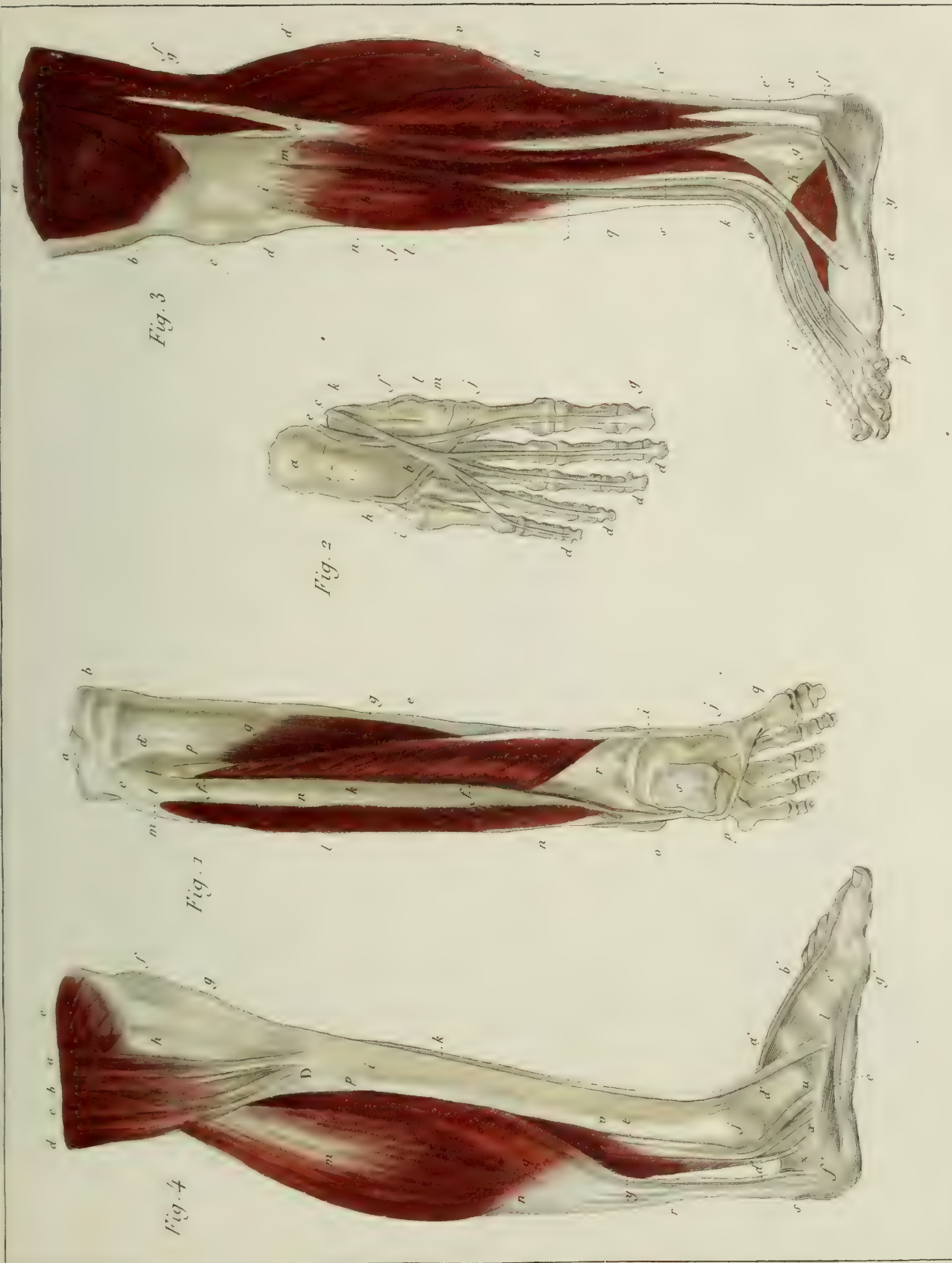

Fig. 4



Fig. 3



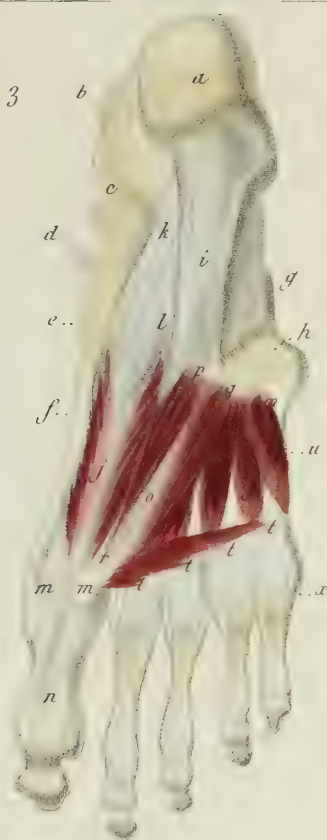

Fig. 5

Fig. 2



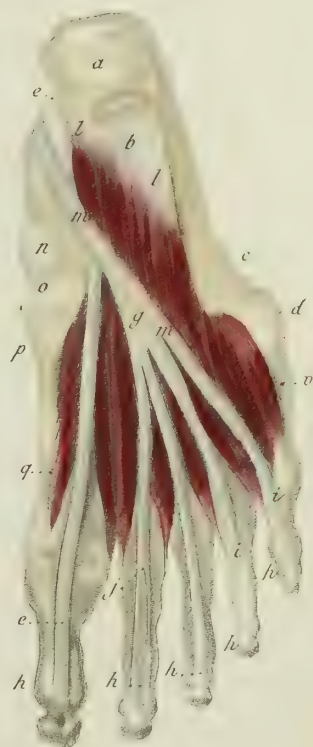

Fig. 1



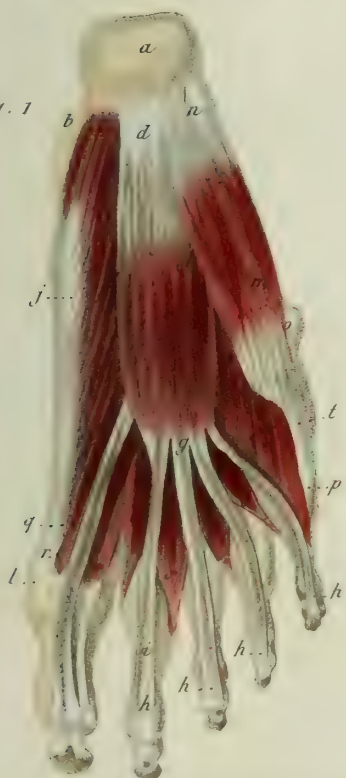

Fig. 1

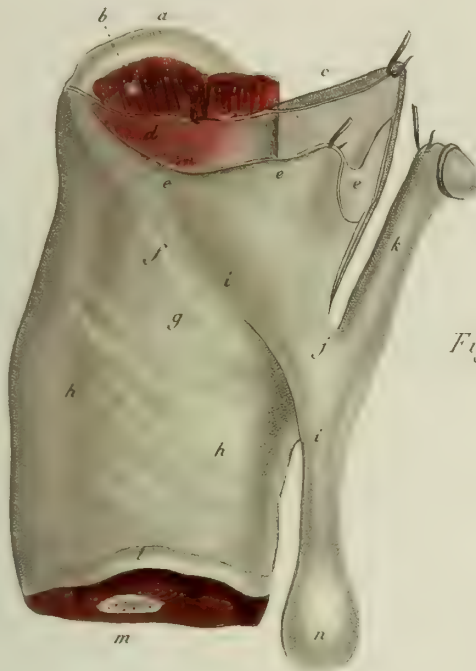

Fig. 2



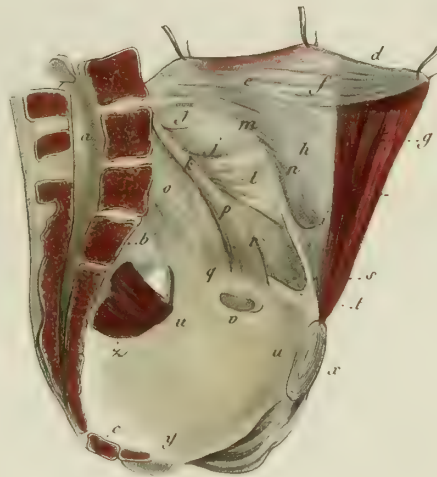

Fig. 3



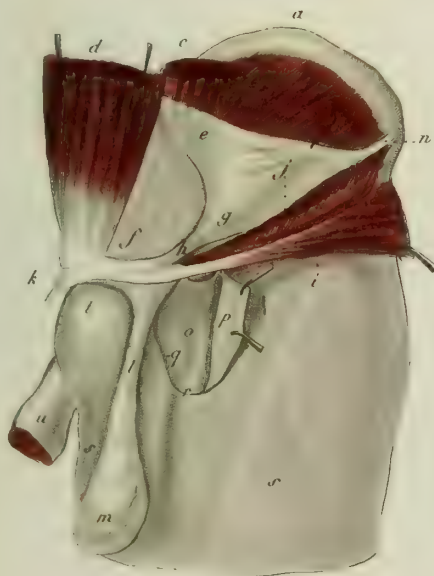

Fig. 4





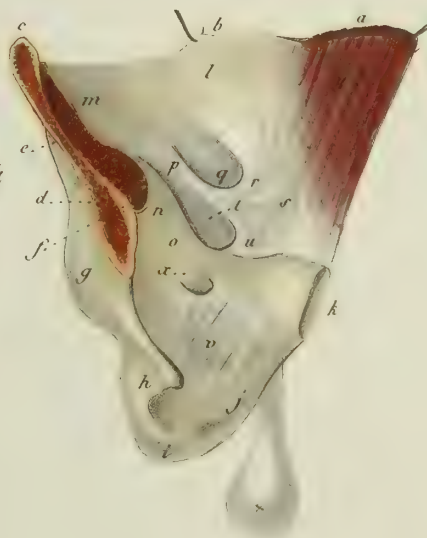

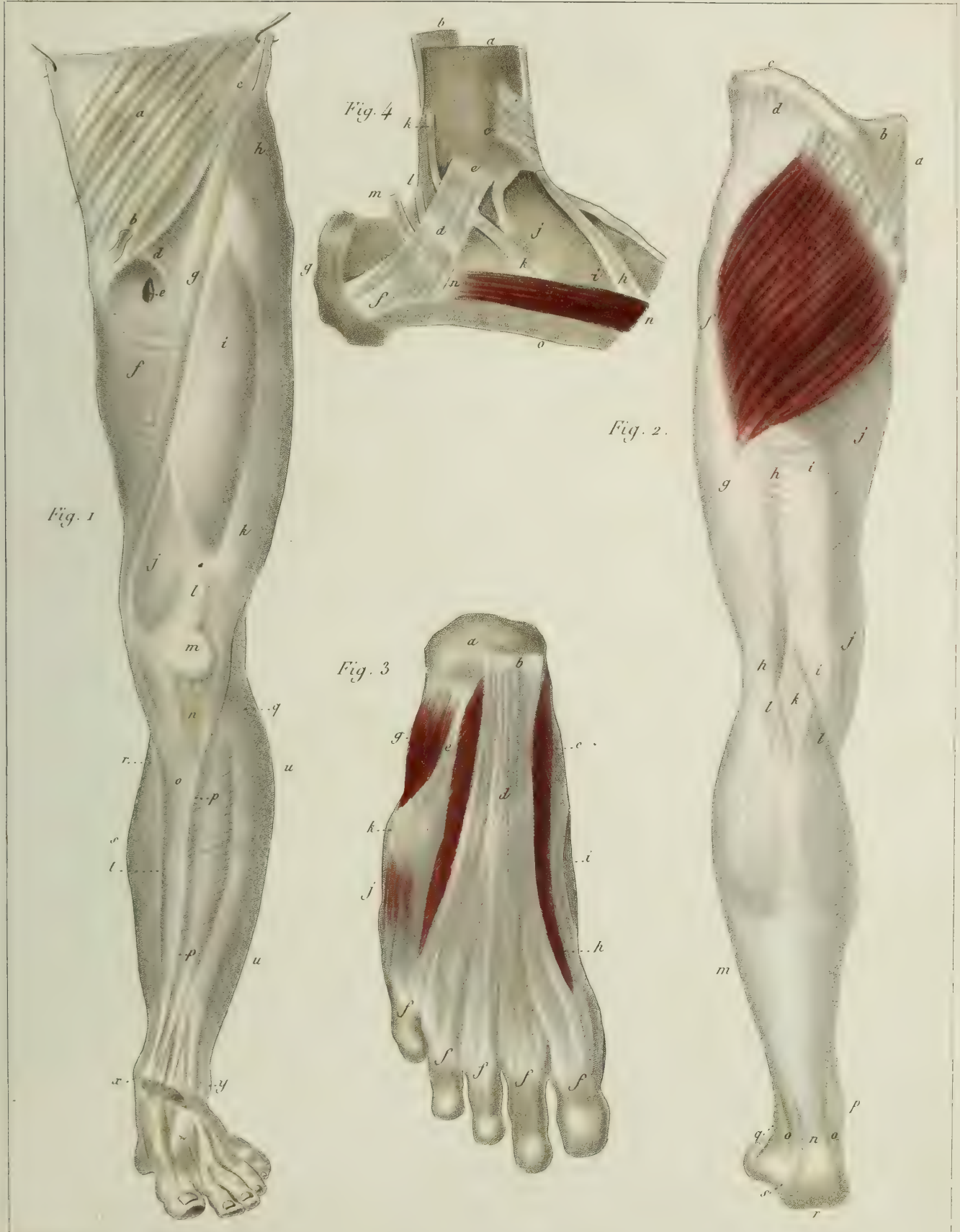

P. Dumenil Dir.

APONÉVROSES D'ENVELOPPE DU MEMBRE INFÉRIEUR.

